

Mucogingival surgery for a single deep mandibular recession



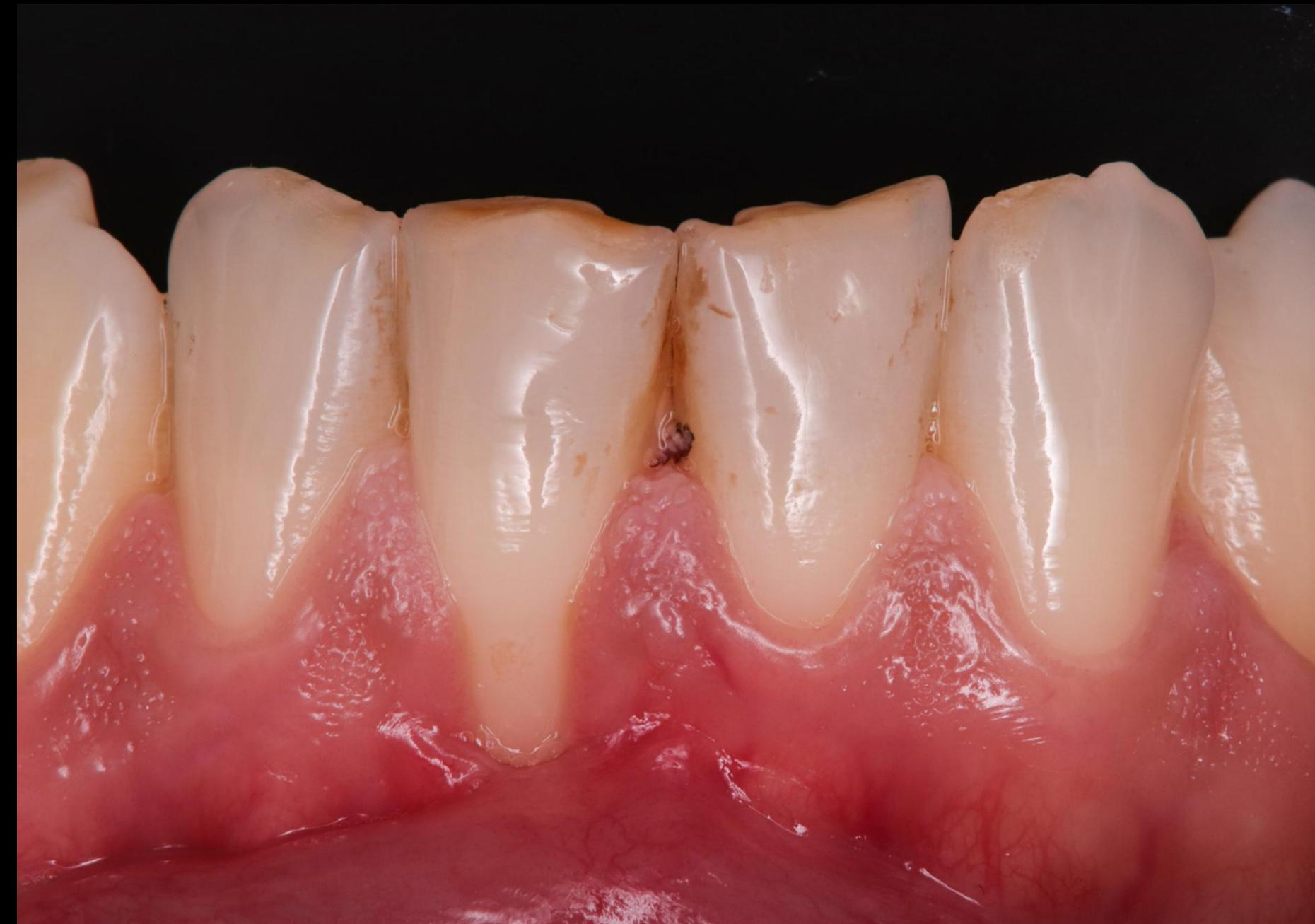

- 30y old male, smoker, >20cig/a day
- Miller cls II/ Cairo RT1
- PI<25%, BI<10%
- Objective -restore aesthetics with complete root coverage and better plaque control for the patient.
- 2 step technique – FGG,6mo, CAF



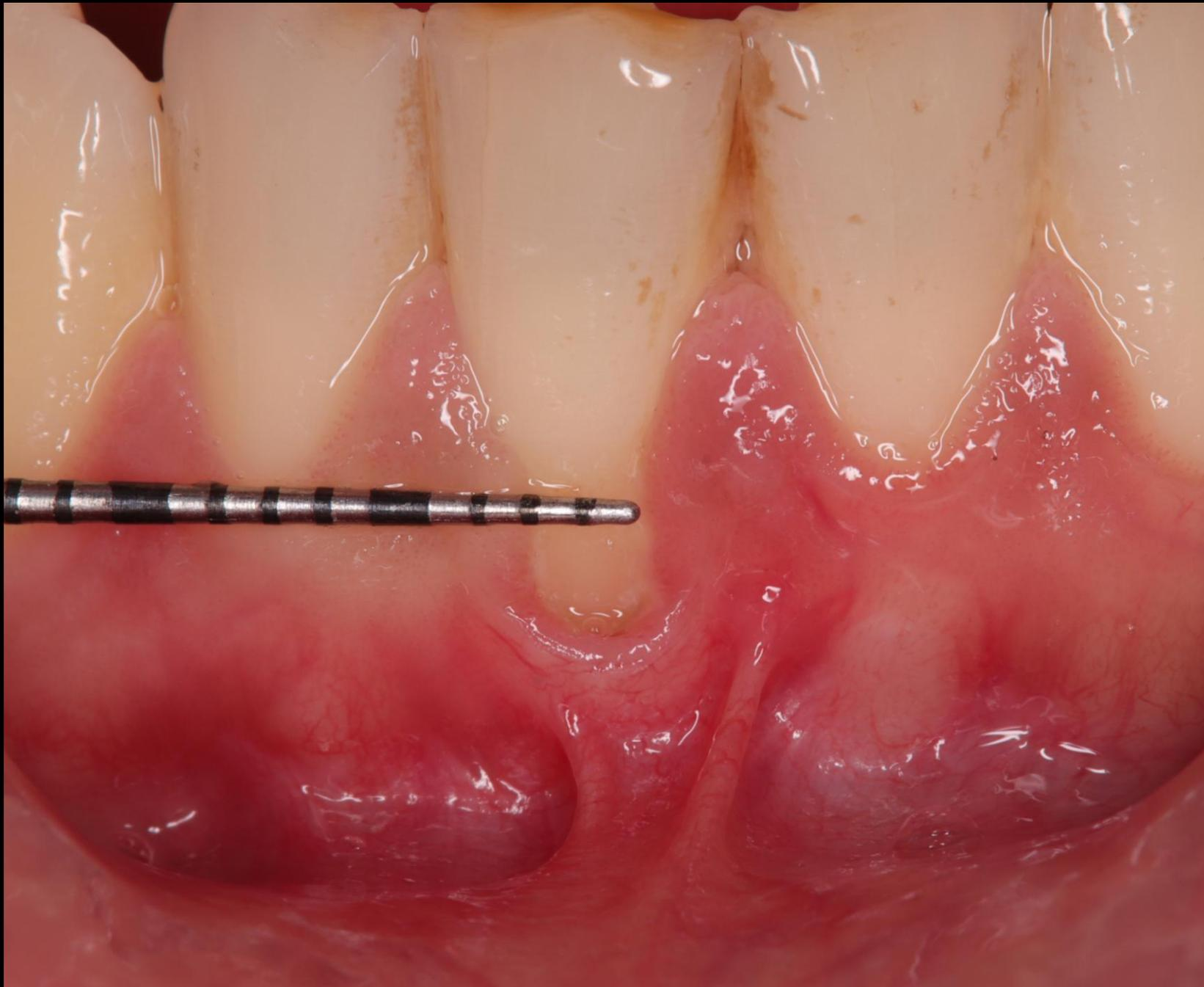

- No KG
- High frenulum insertion
- Prone to abscesses
- Subgingival calculus



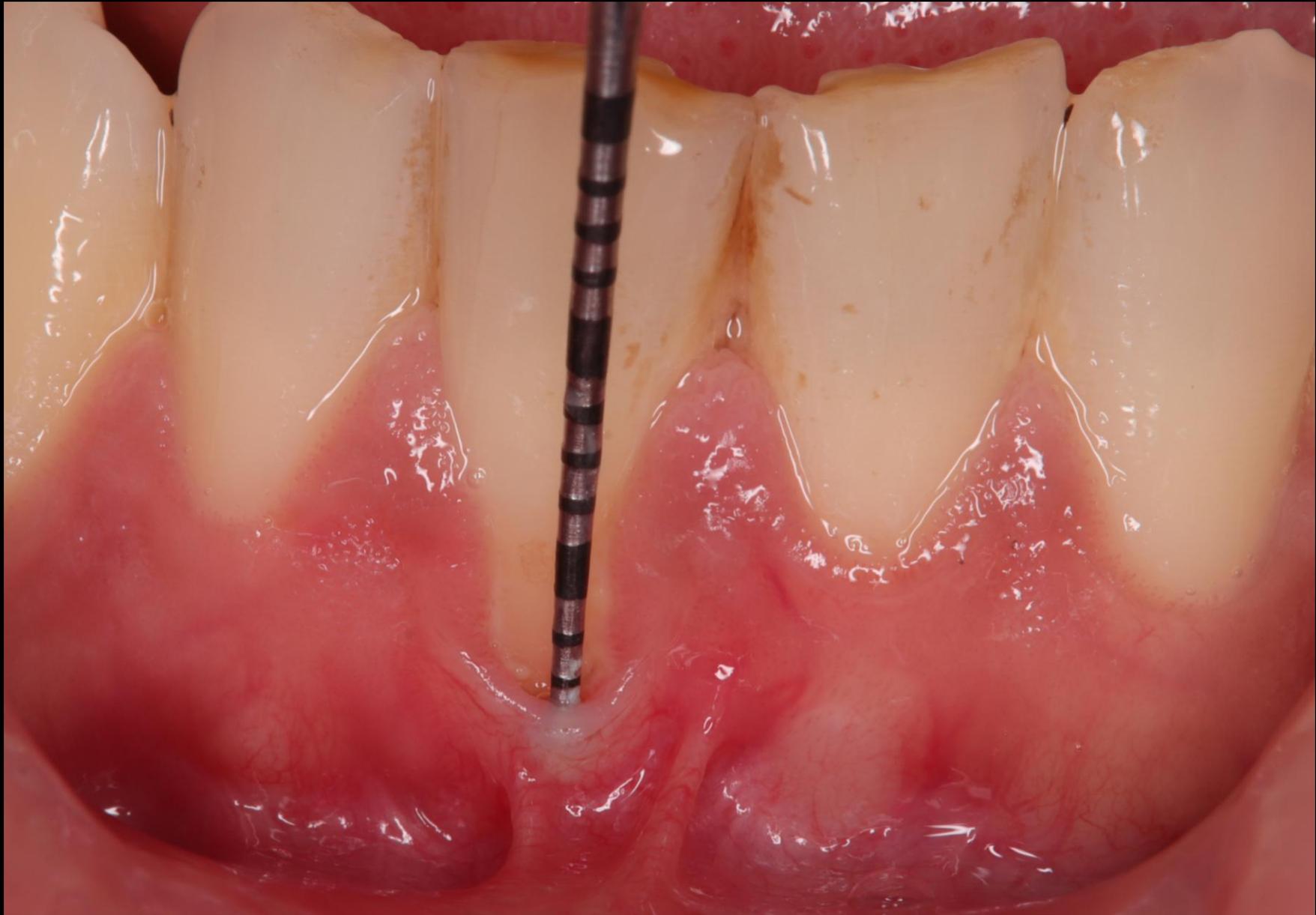

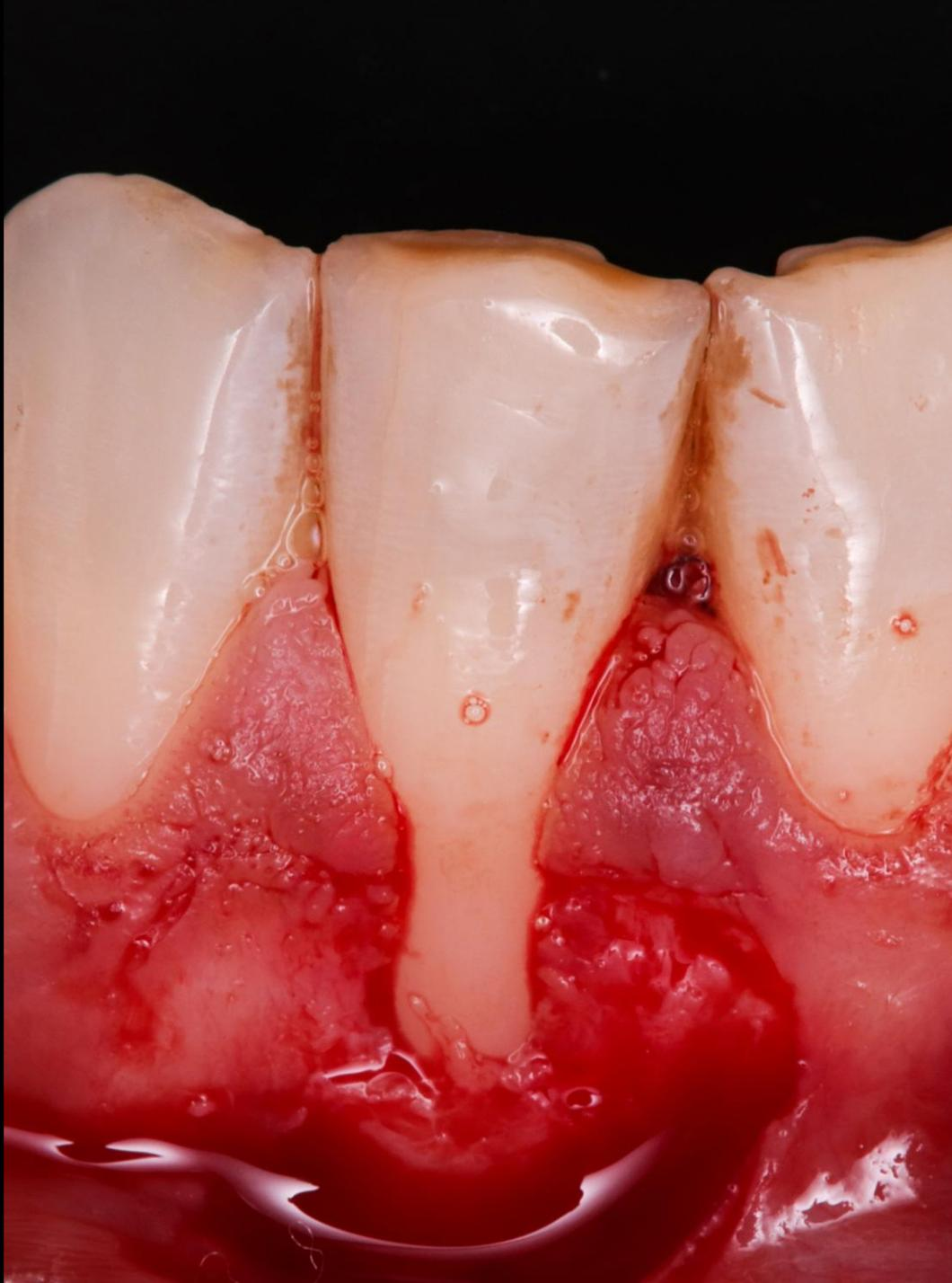

- Recipient bed preparation

Free gingival graft



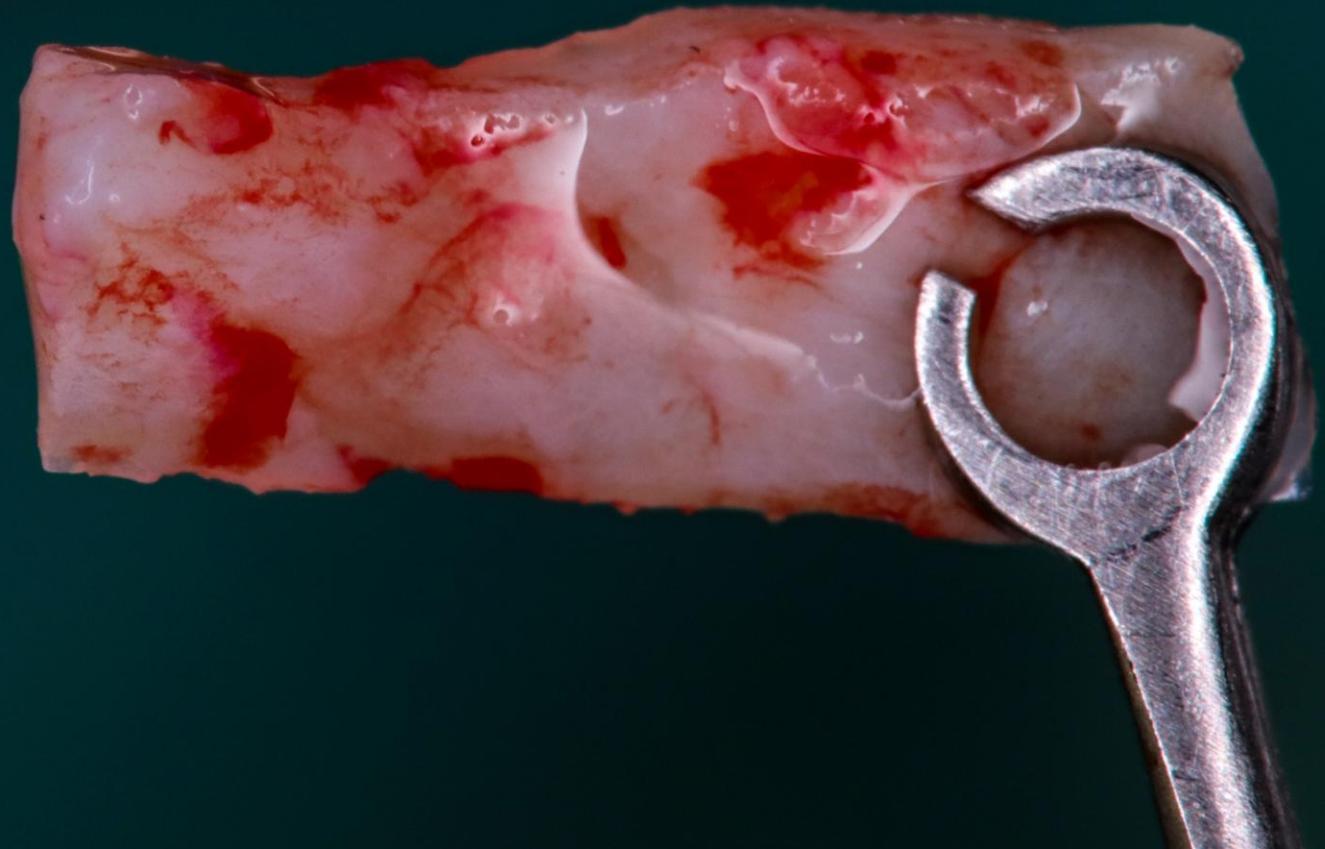

Graft sutured on recipient site



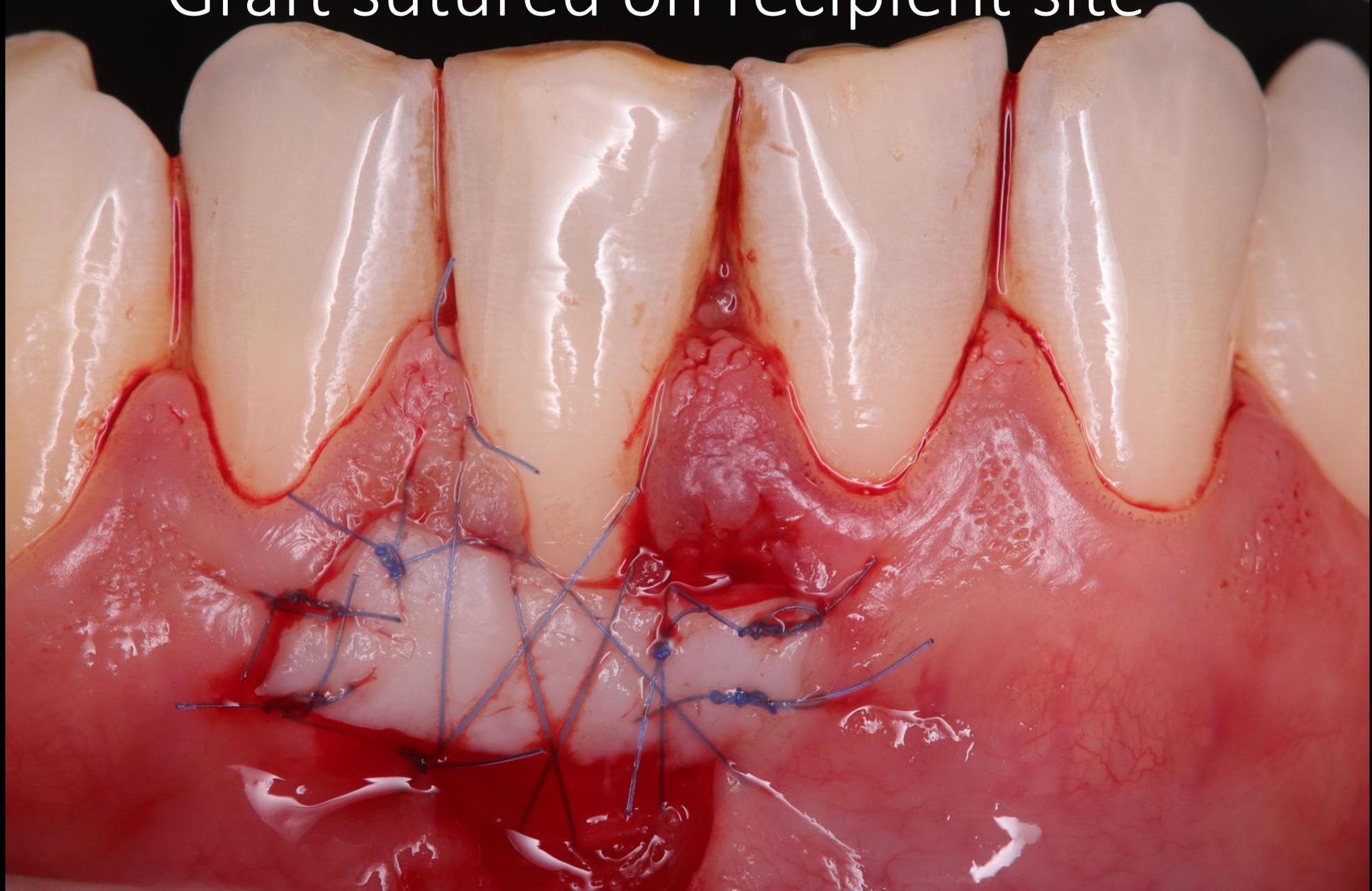

Donor site sutured with hemospon in place

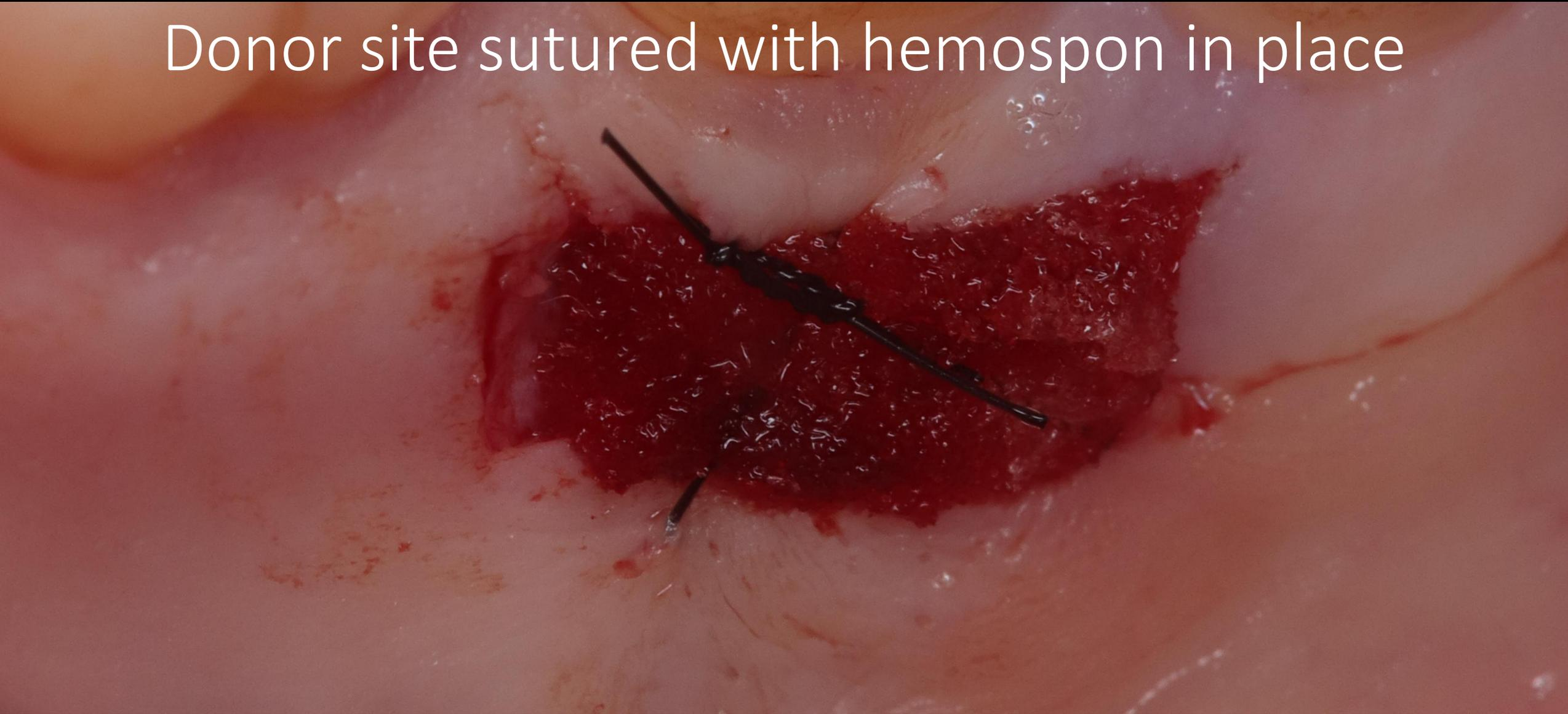

Second step – coronally advanced flap



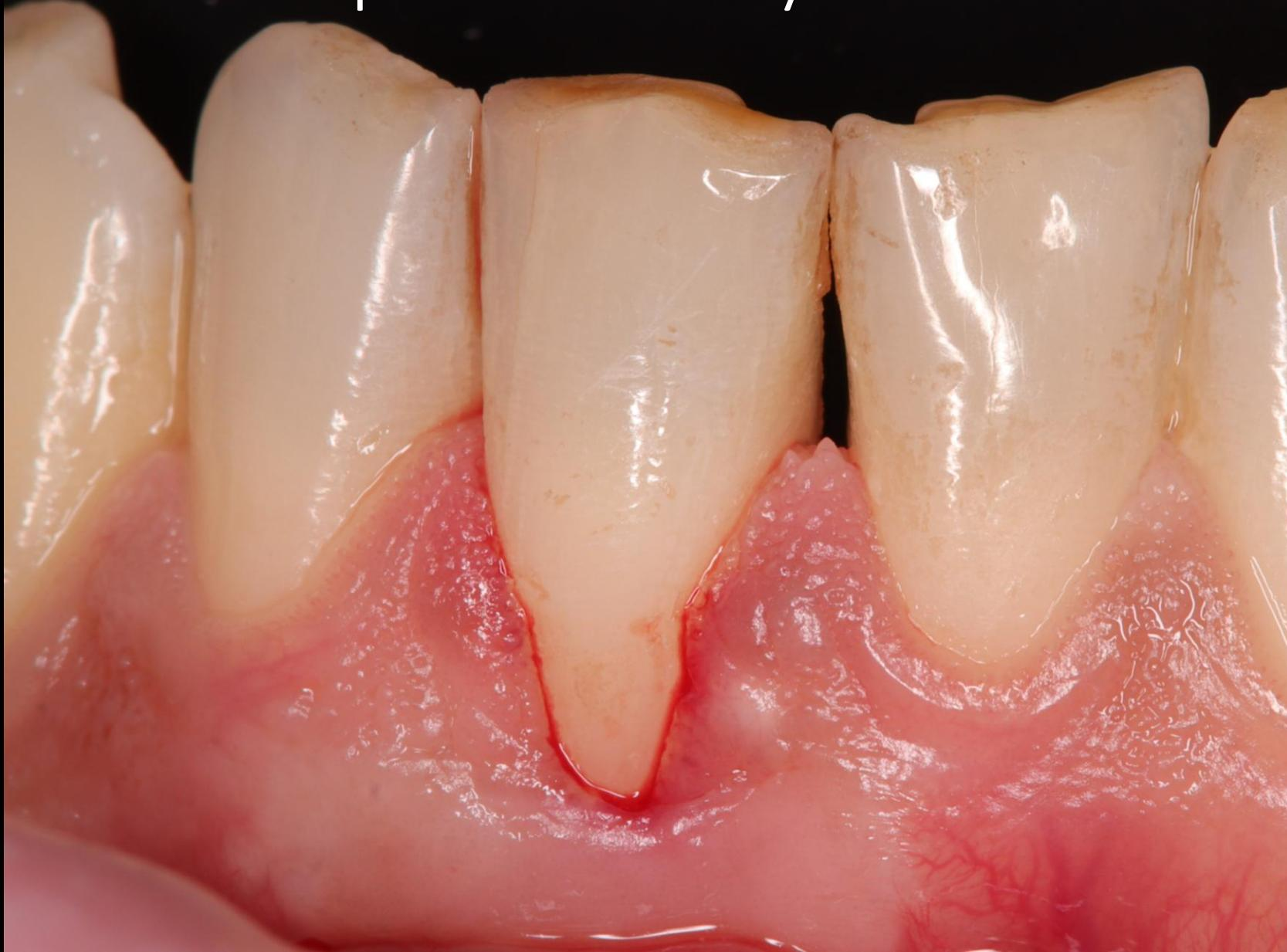

Flap design

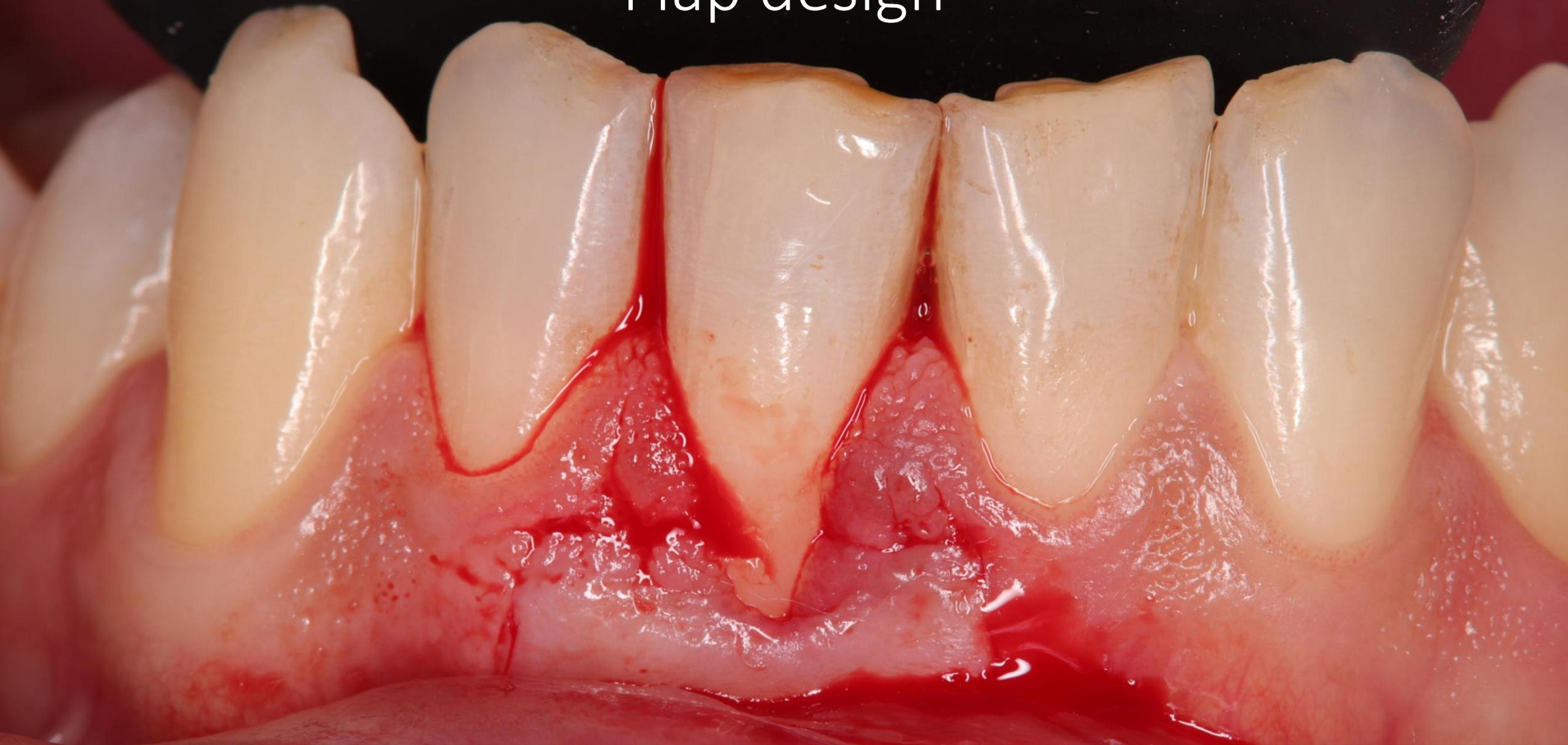

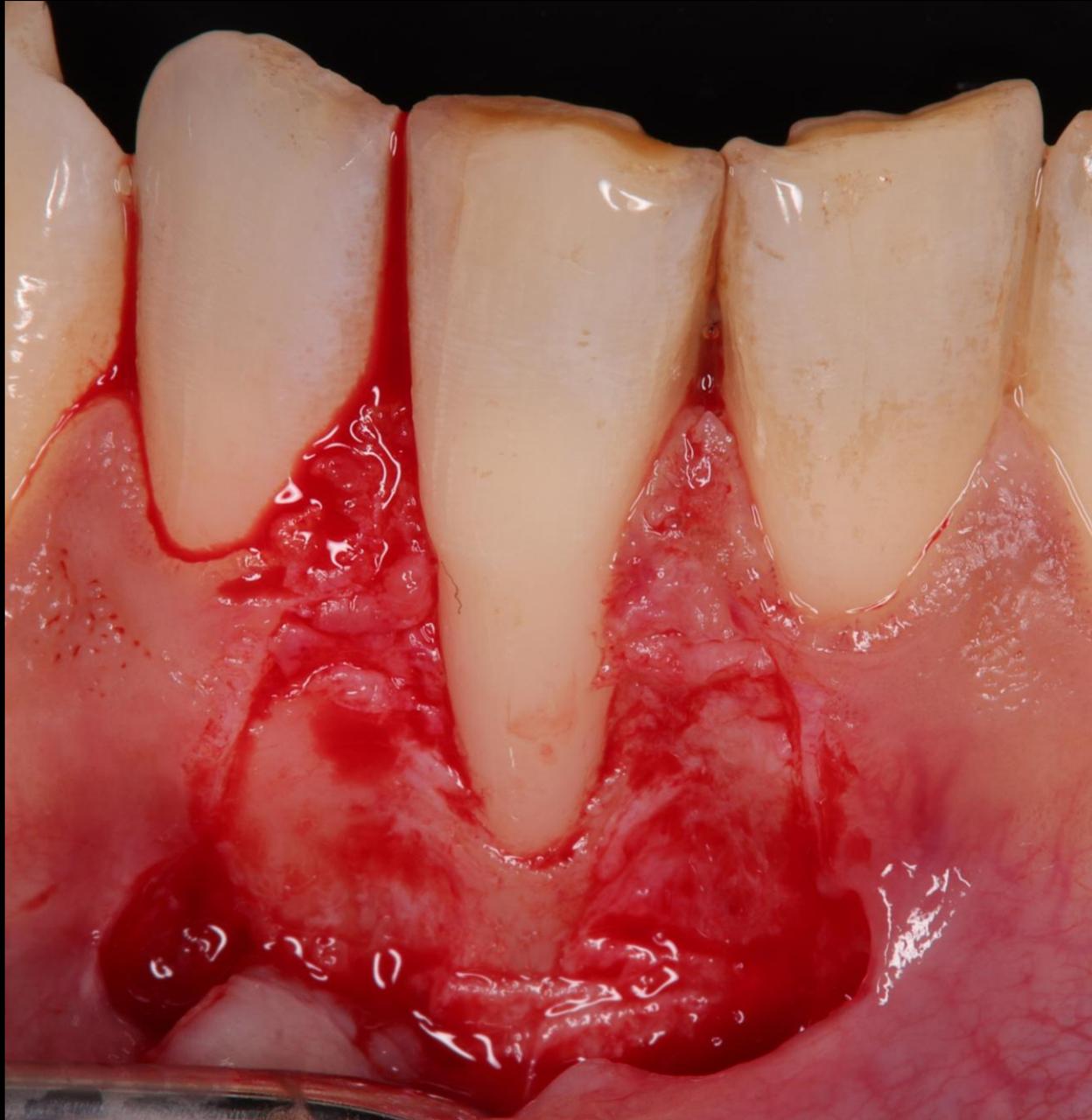

Flap reflected
ST/FT/ST

Root debrided

Passive coronal advancement





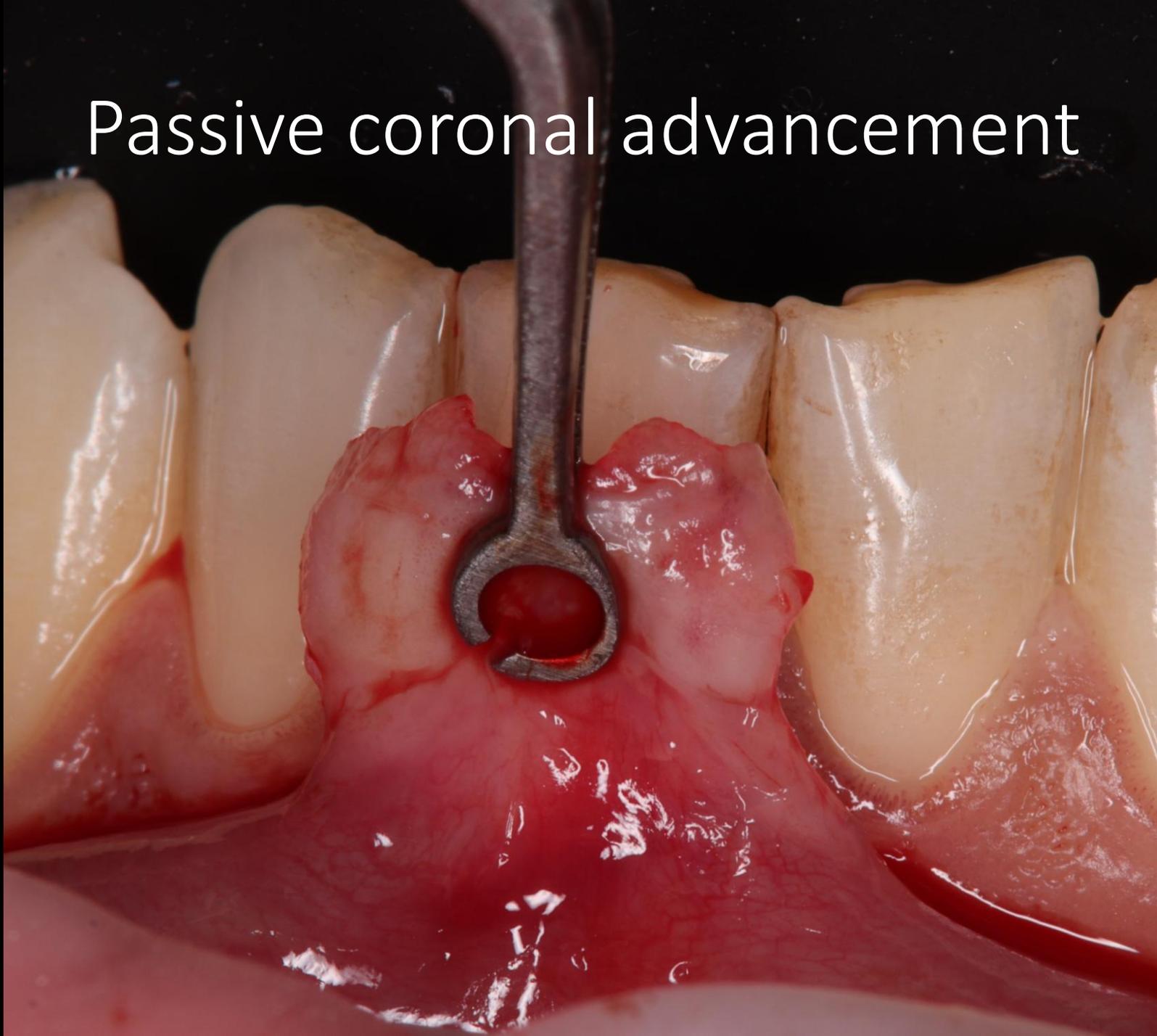

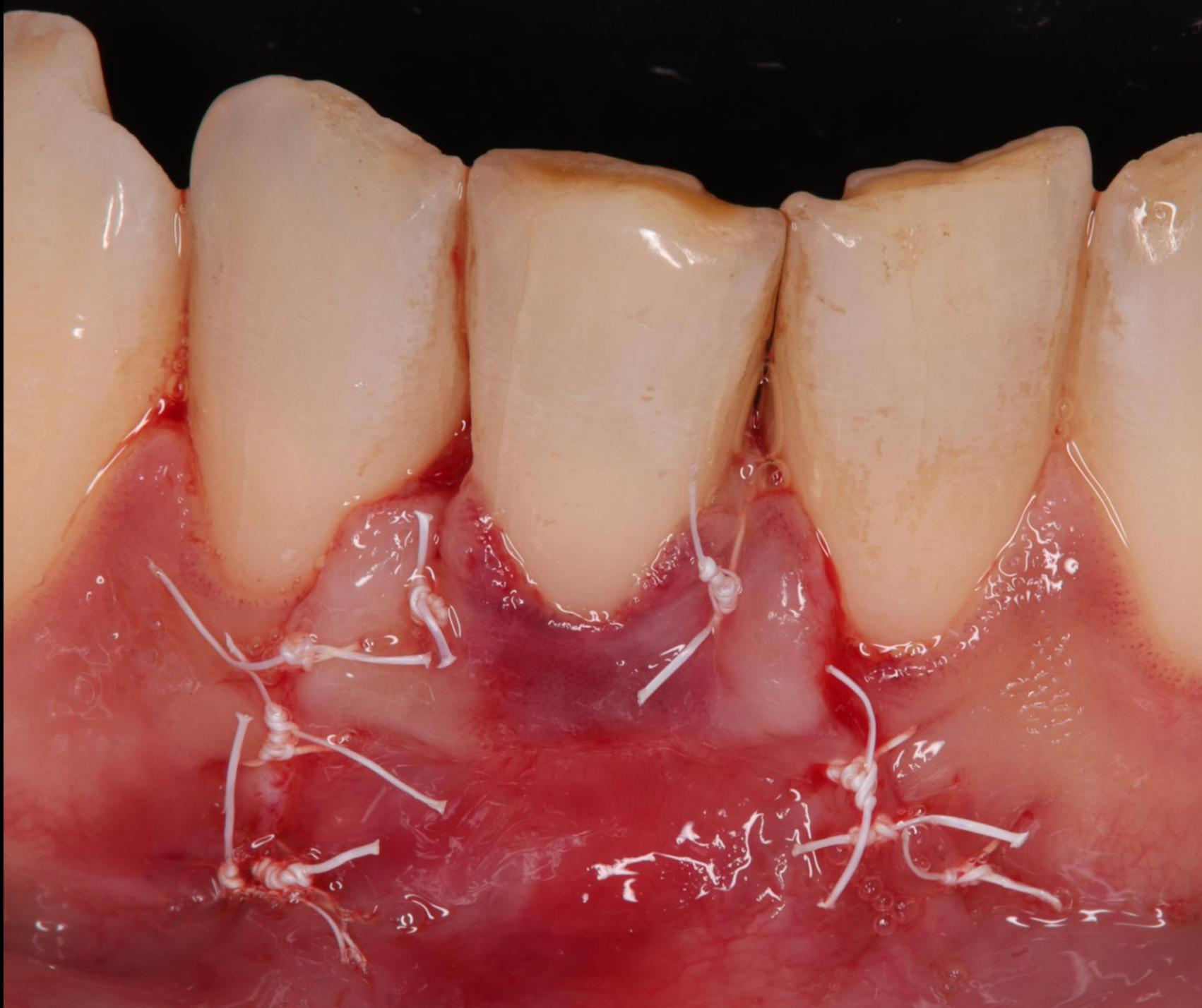

2 weeks healing



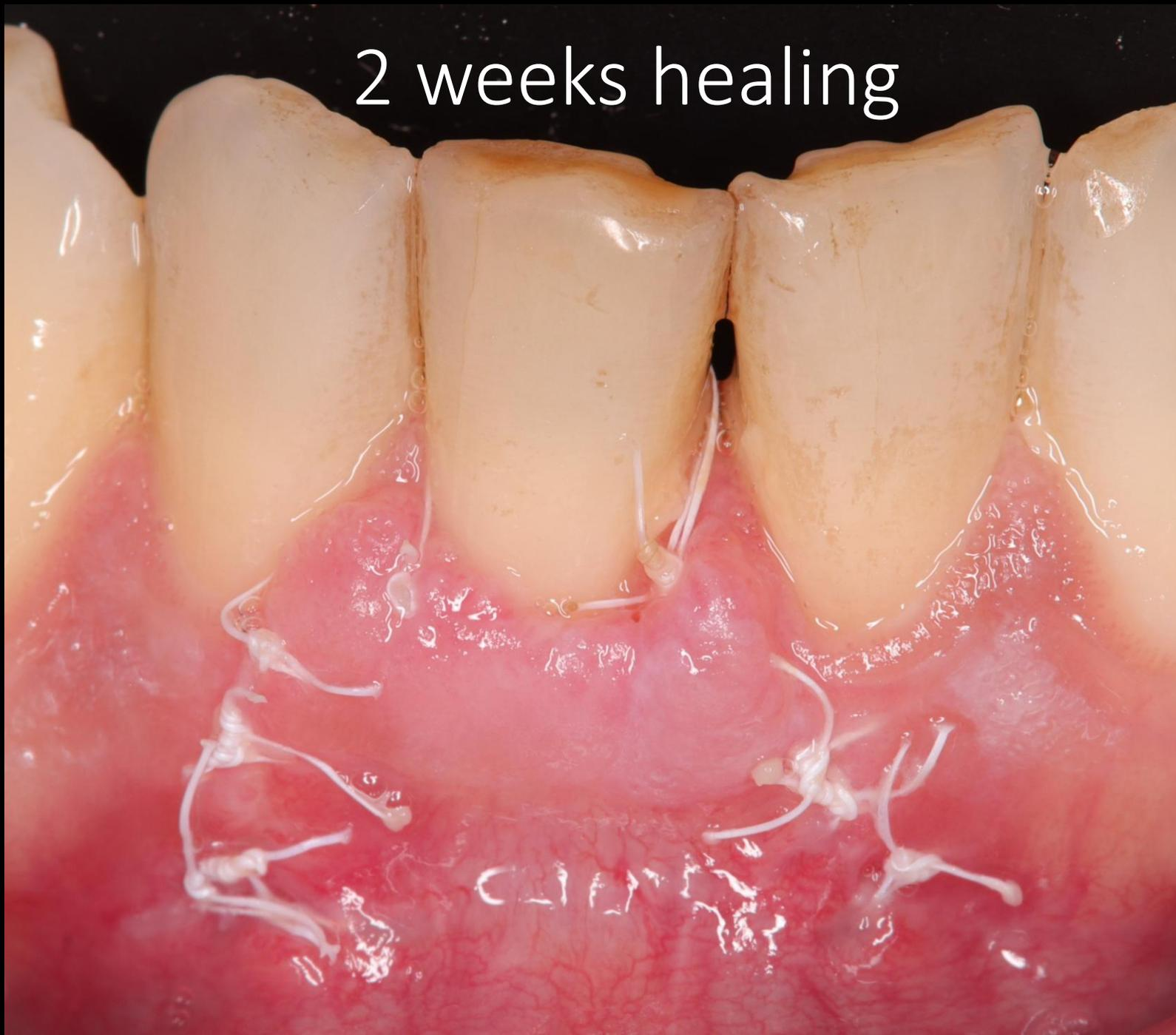

2 years follow up



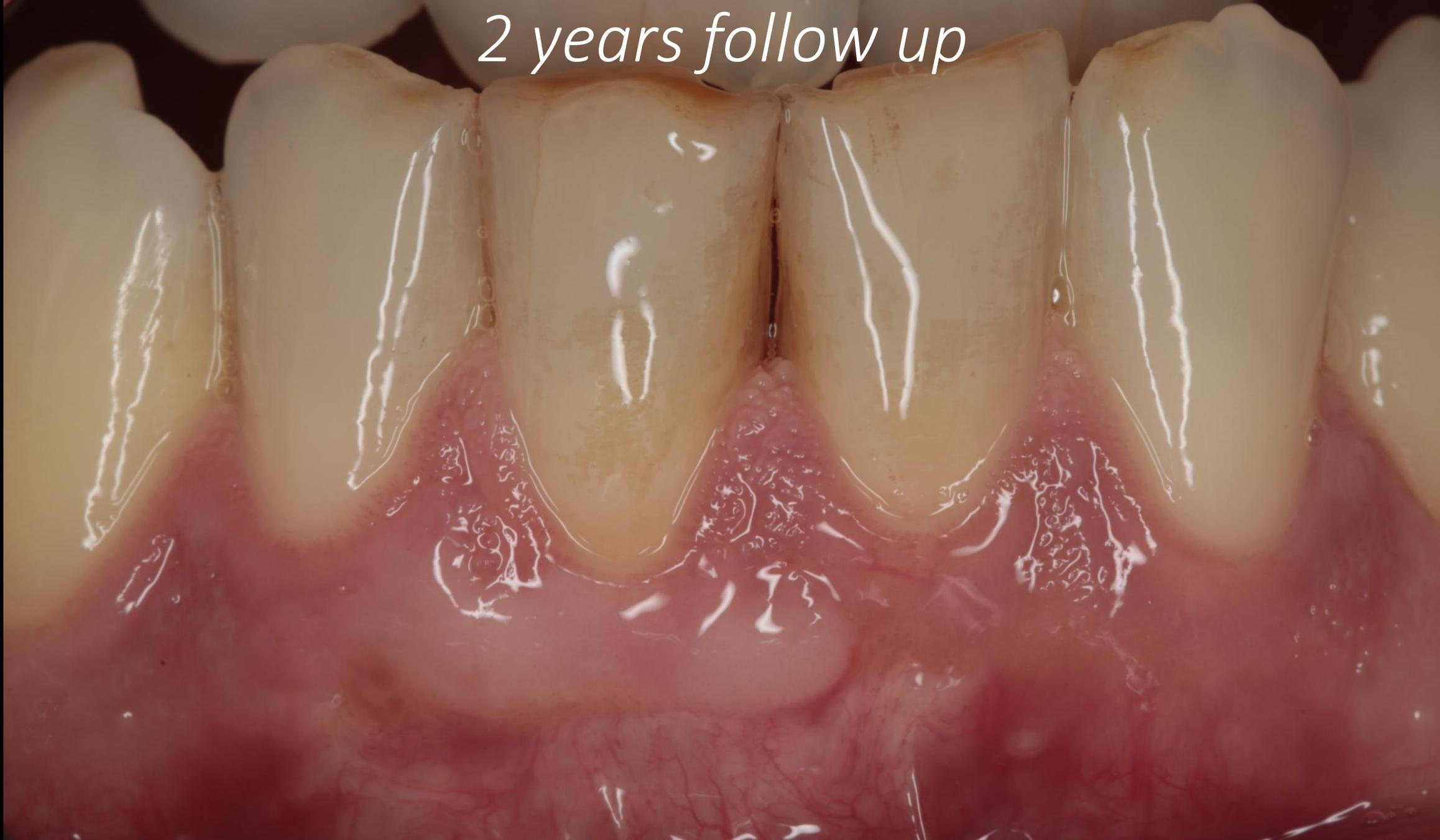

Baseline



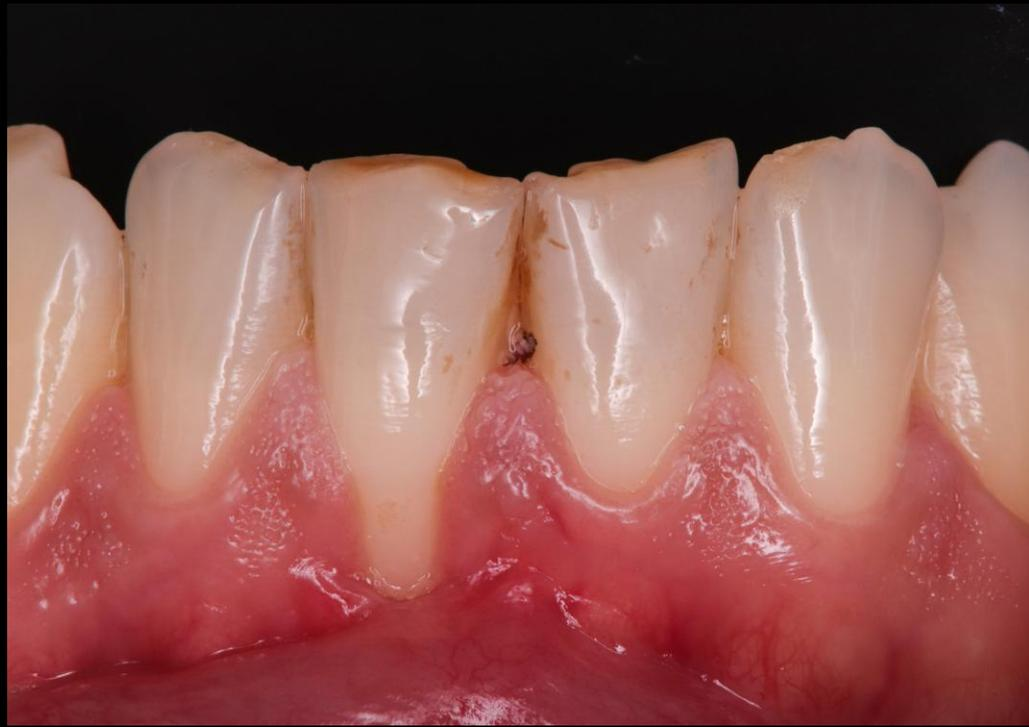

2 years later



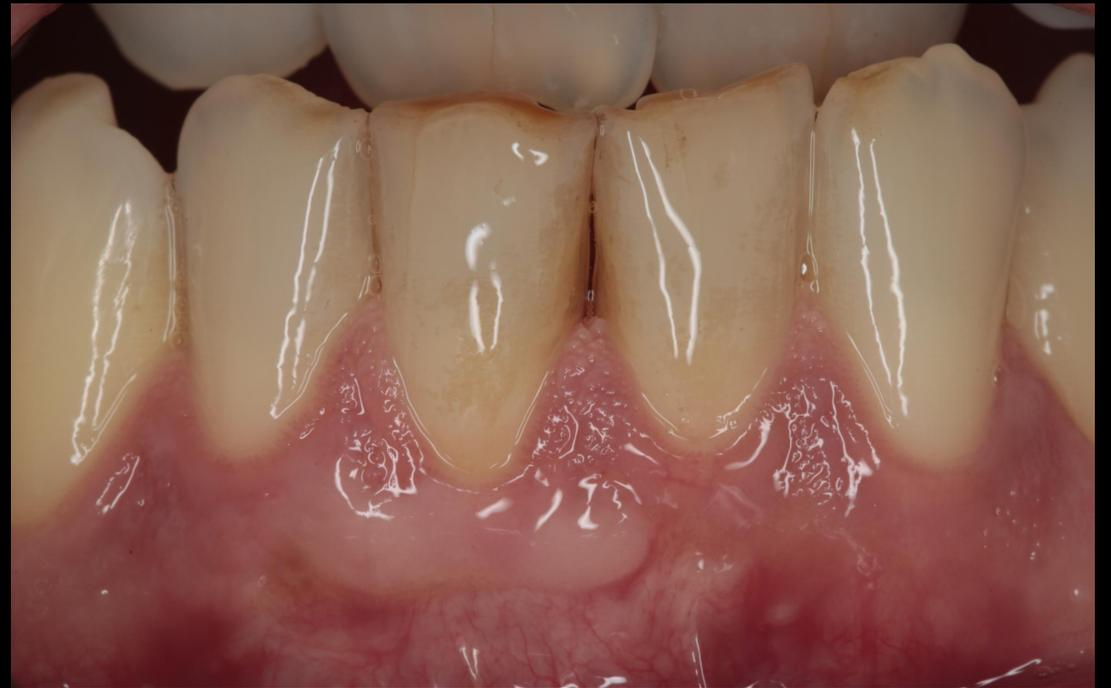

7 years follow up

