Tratamentul chirurgical al unei retractii gingivale
unice, mandibulare

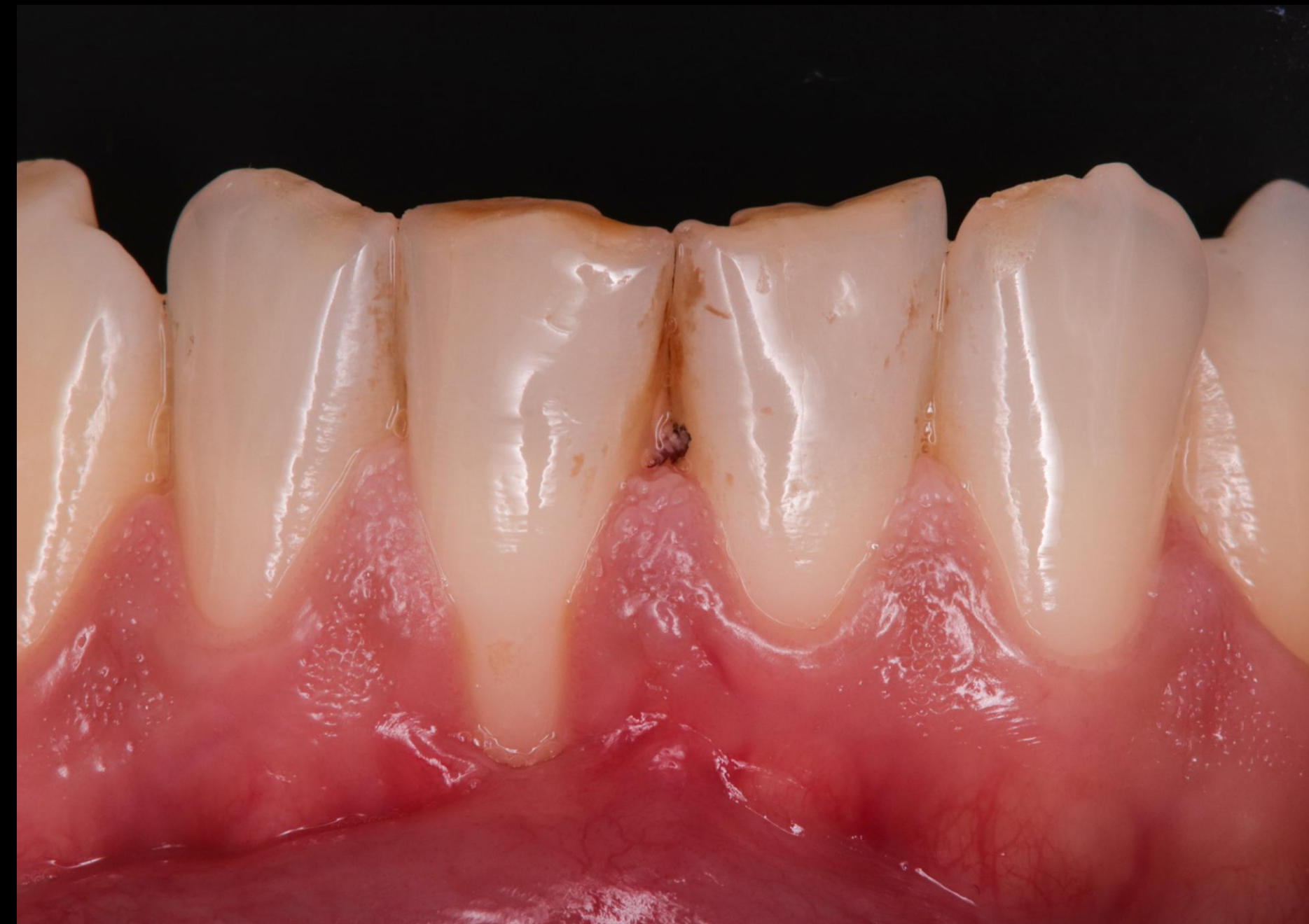

- Barbat 30ani, fumator, >20tig/pe zi
- Miller cls II/ Cairo RT1
- IP<25%, IS<10%
- Obiectivul – restaurarea esteticii cu acoperirea completa a radacinii si imbunatatirea conditiilor de igiena
- Abodare in 2 pasi– FGG,6luni, CAF



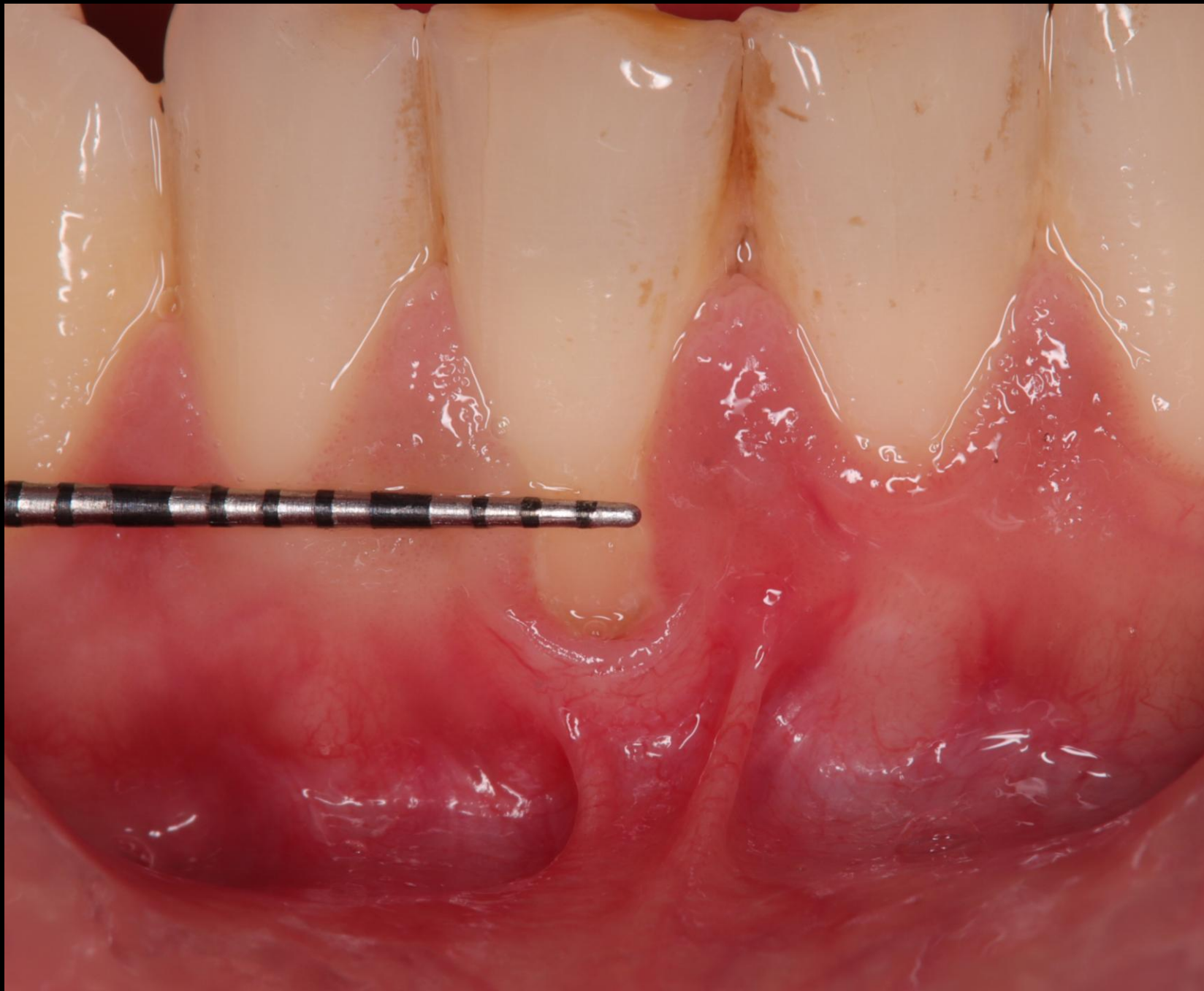

- 0 GK
- Fren cu insertie aberanta
- Abcese gingivale in antecedente
- Frecvent tartru subgingival

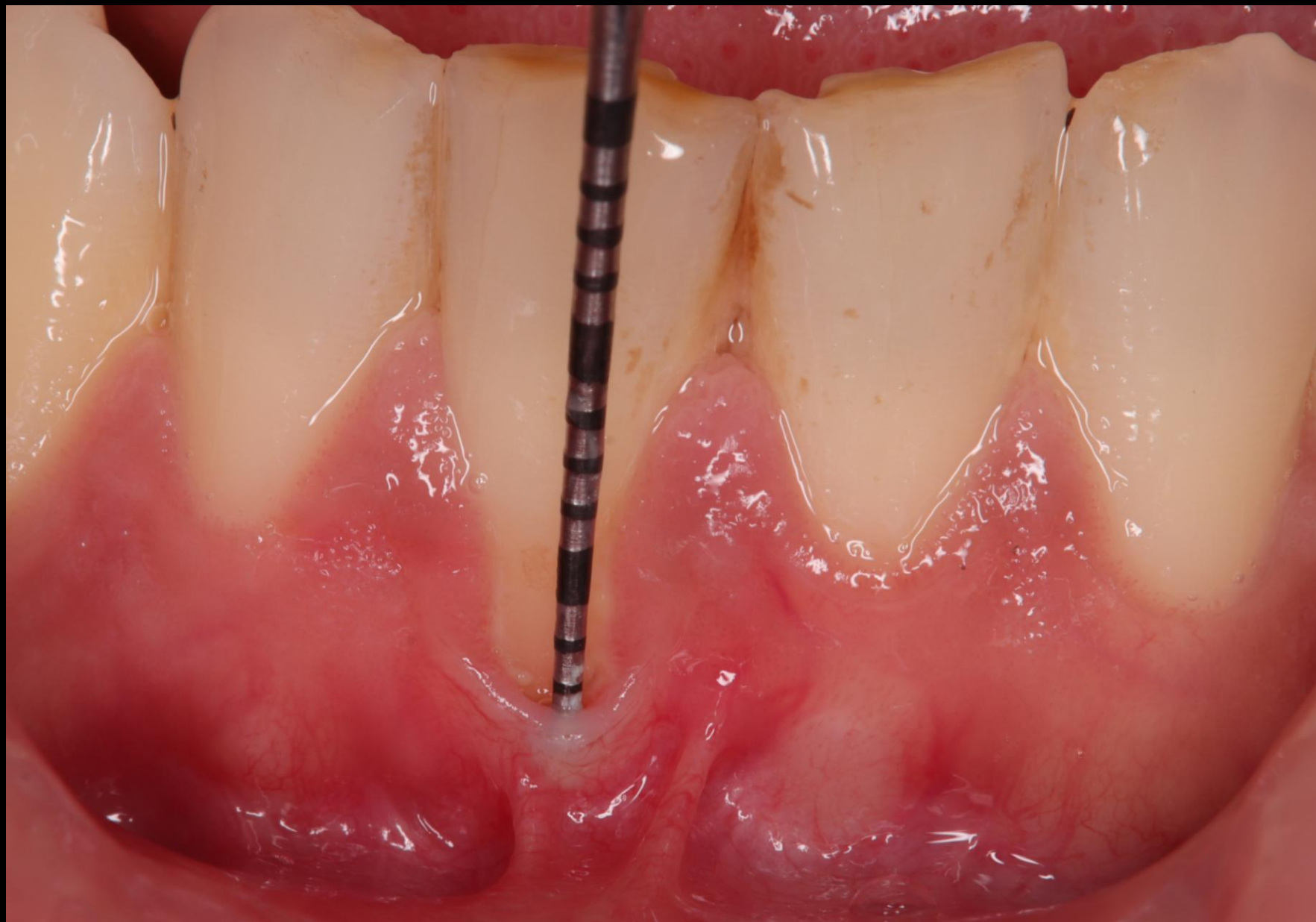

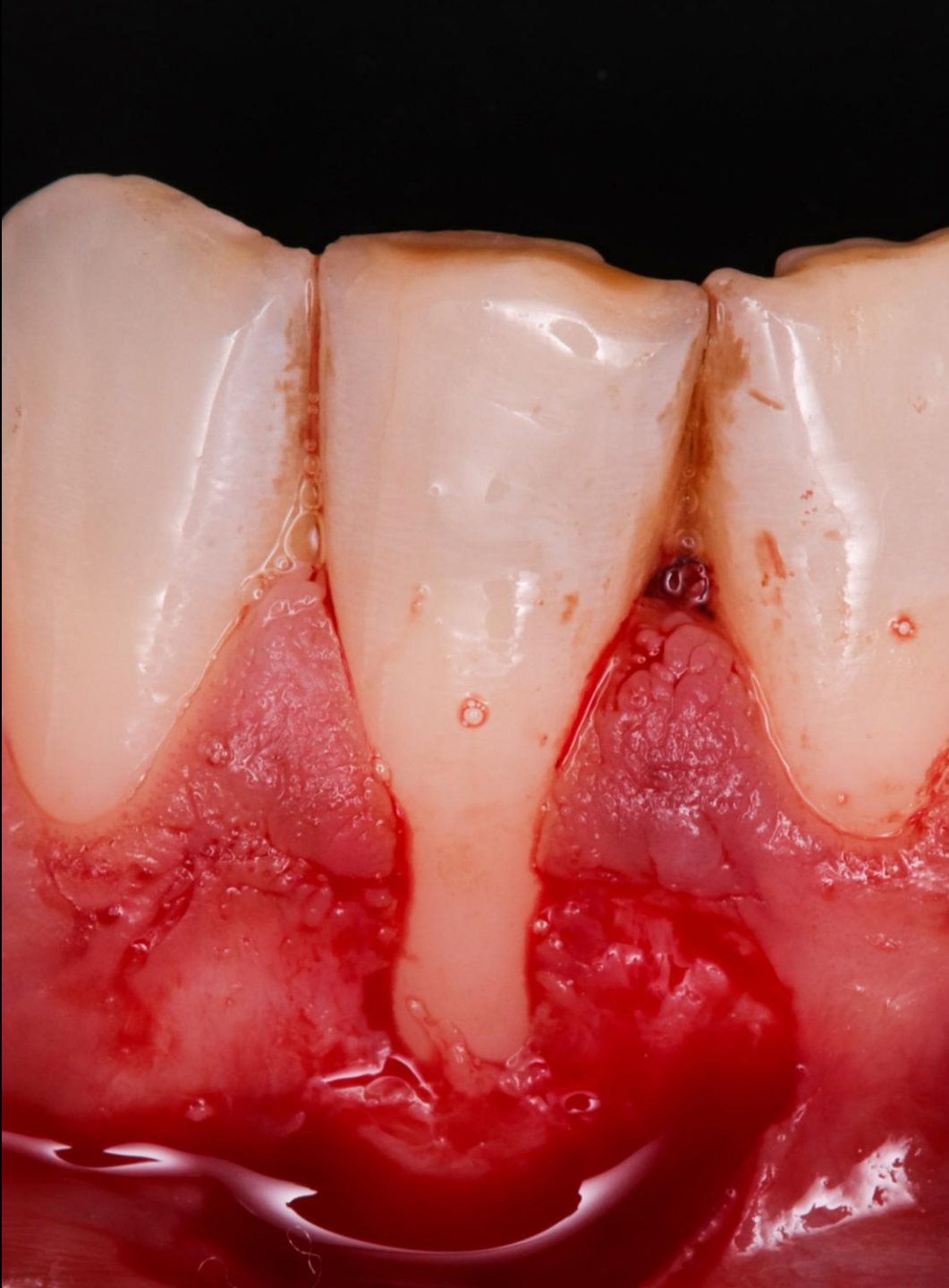

- Prima etapa –
greafa libera

Prepararea patului
receptor

Grefa gingivala libera



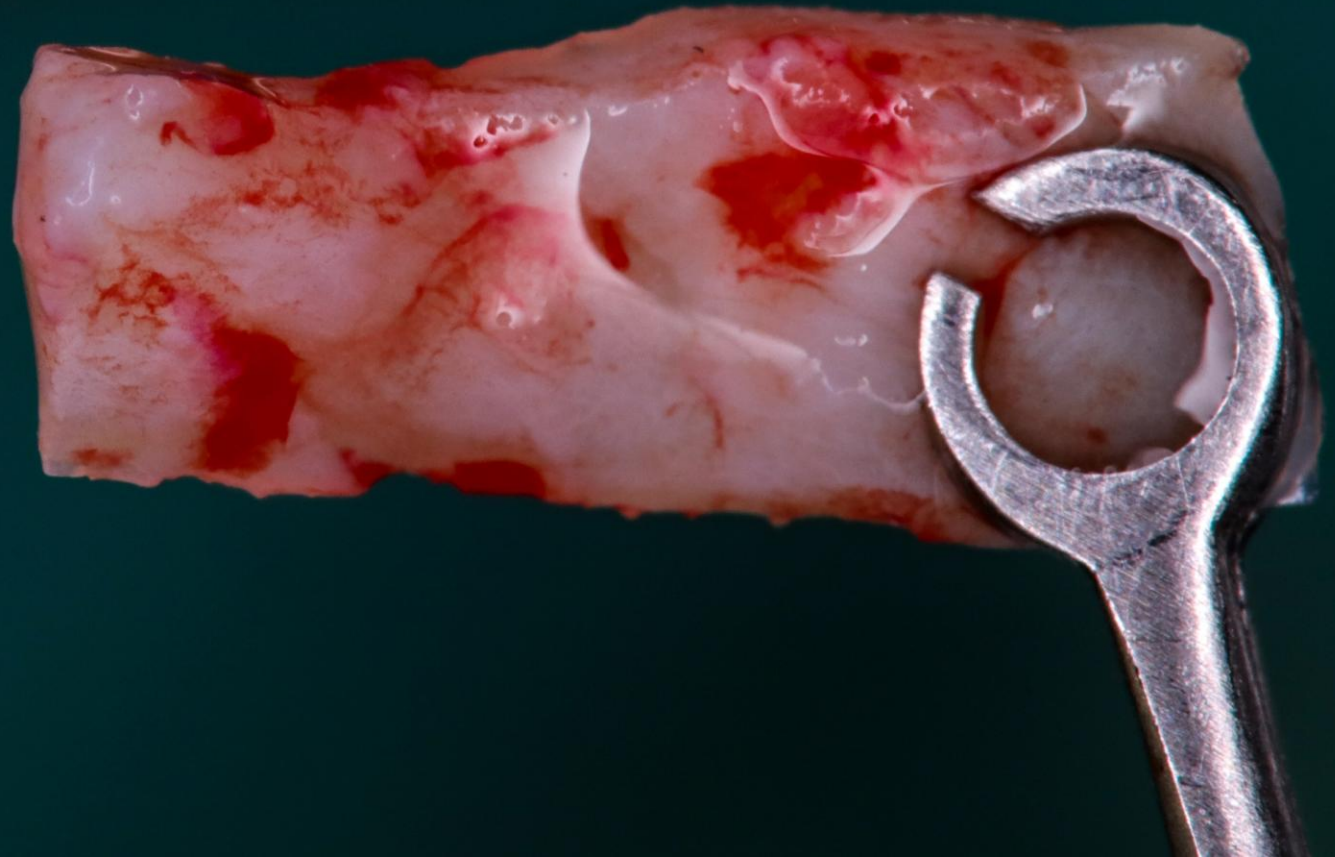

Grefa suturata pe pozitie



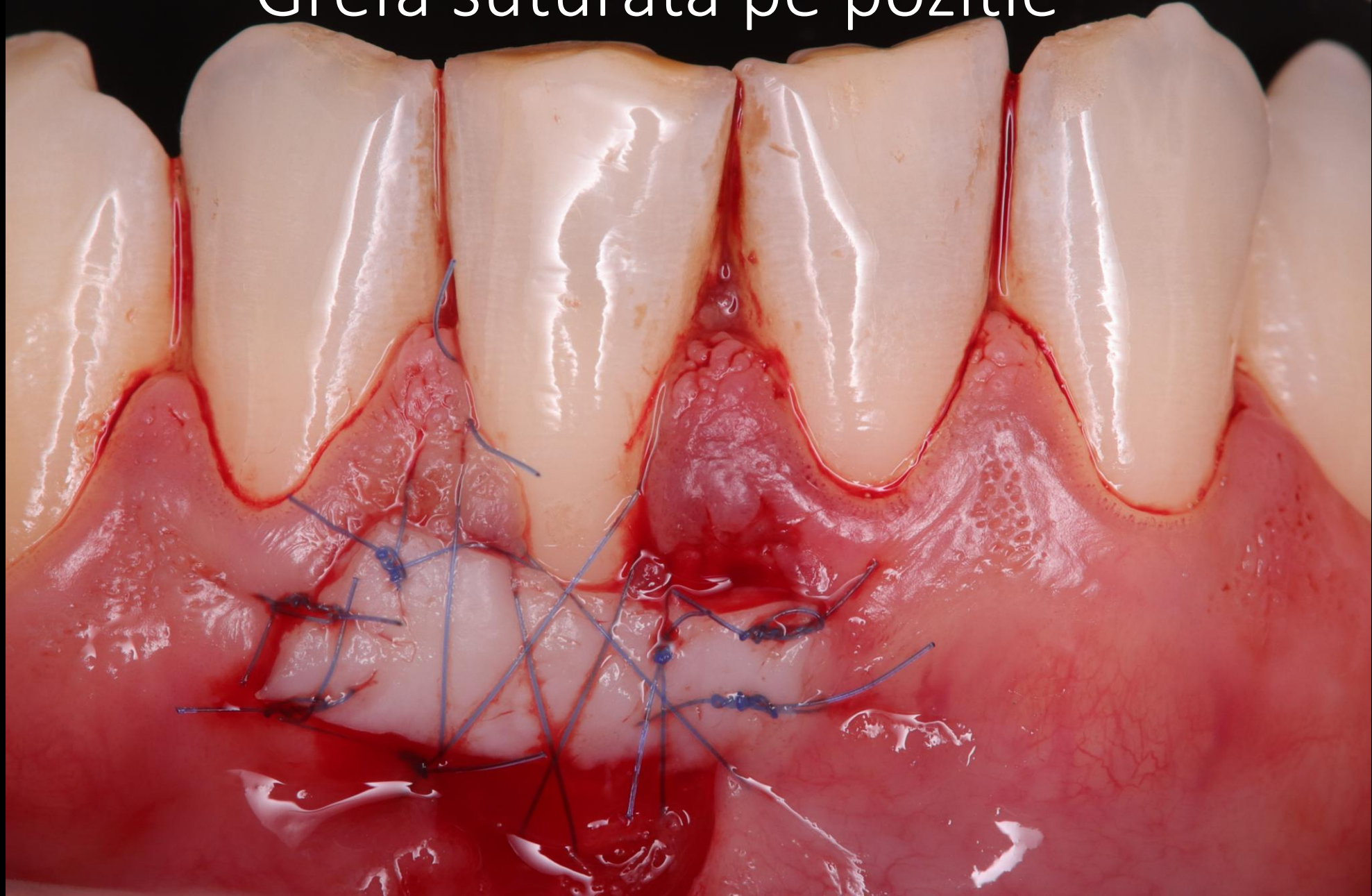

Situl donor suturat, cu hemospon pe pozitie

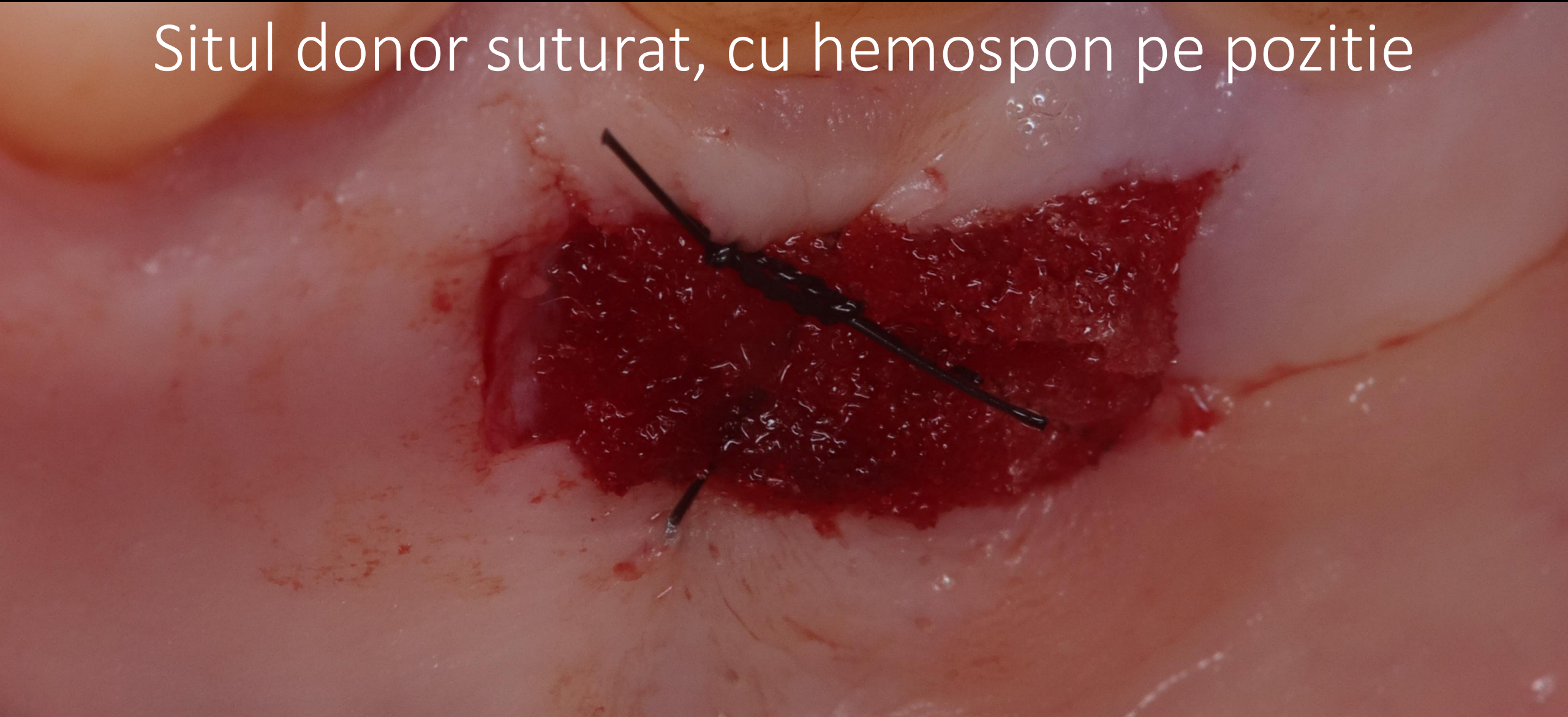

Etapa a doua – lambou repositionat coronar



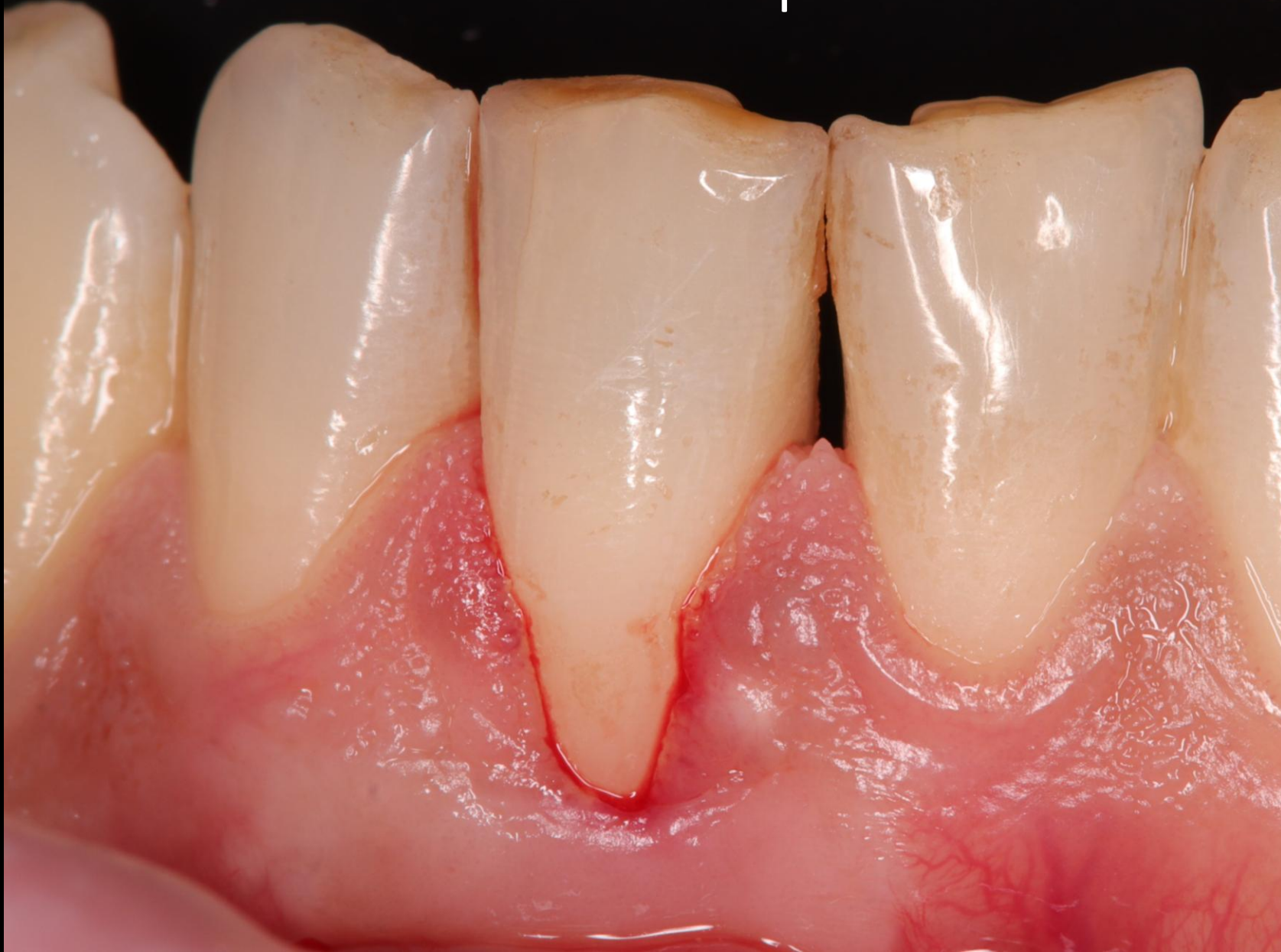

Prefigurarea lamboului





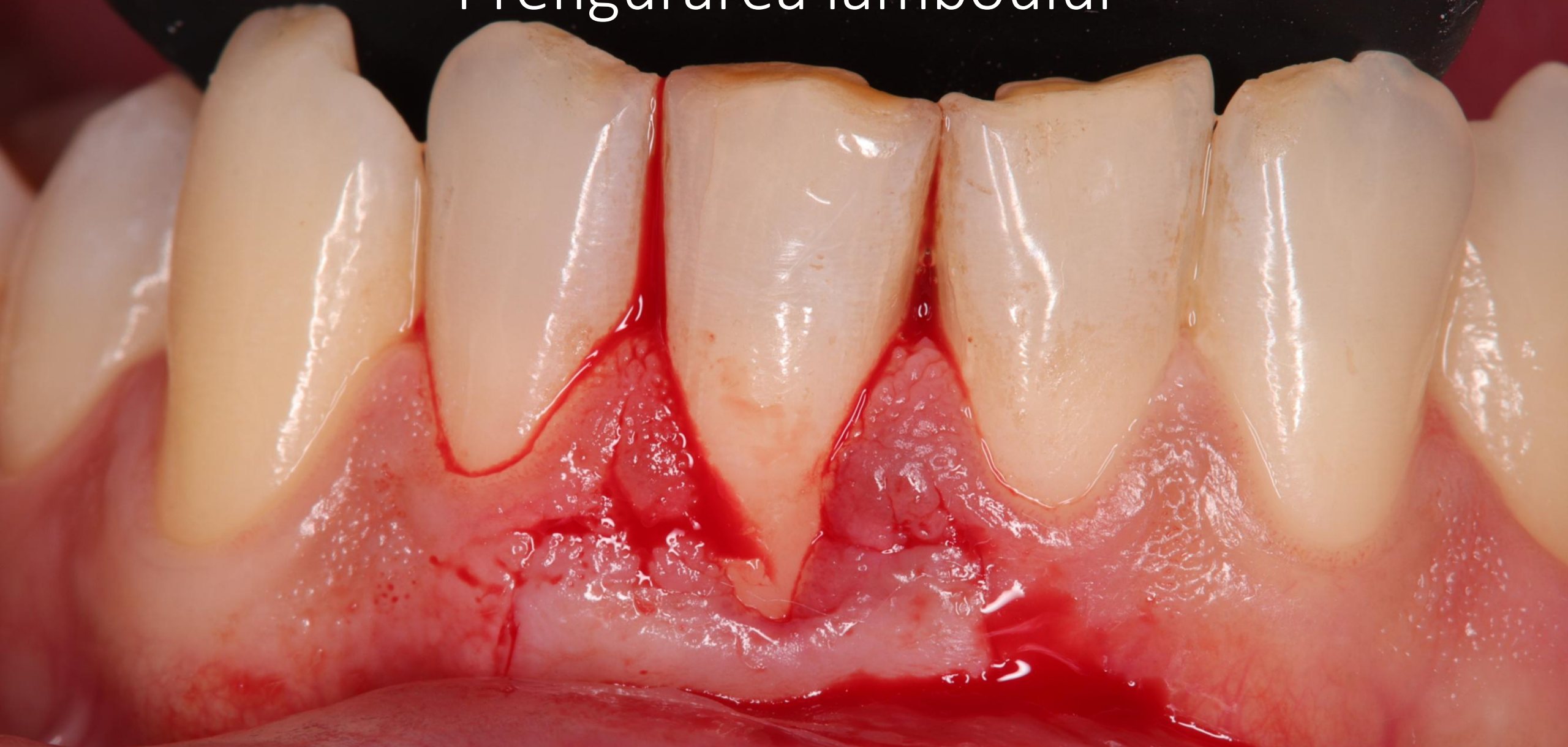

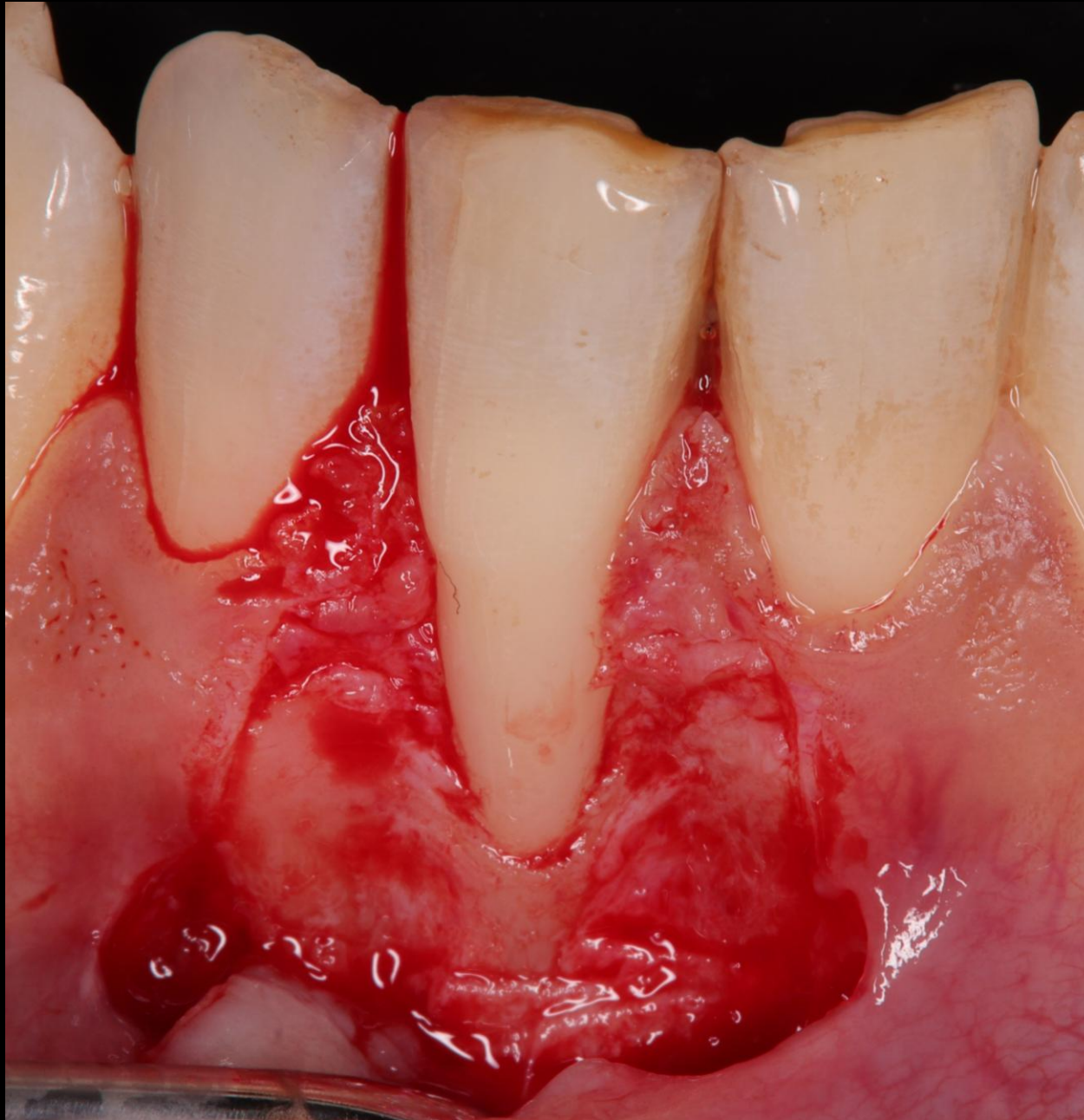

Lambou reflectat
GP/GT/GP

Papile
deepitelizate

Radacina debridata

Avansarea pasiva a lamboului





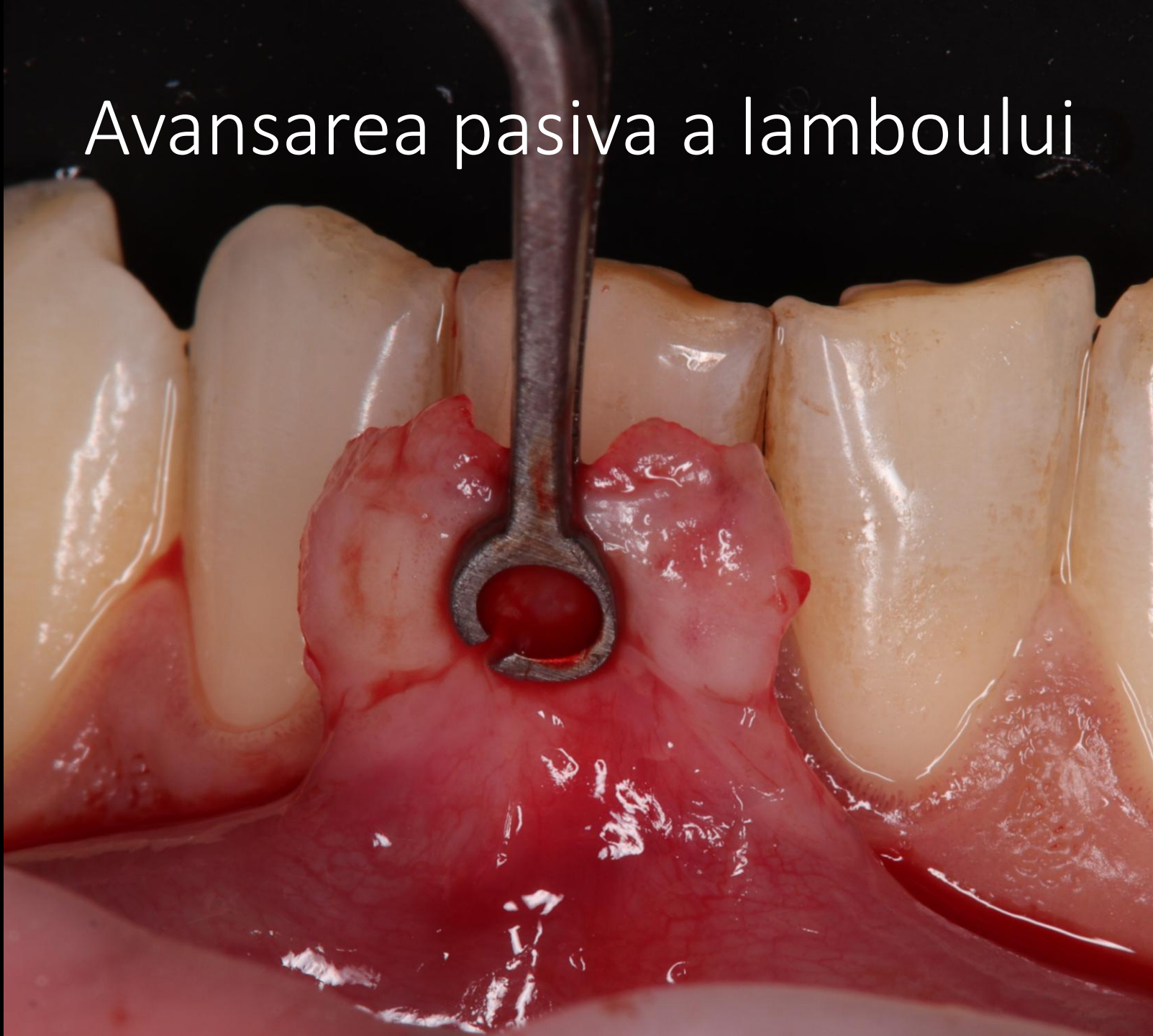

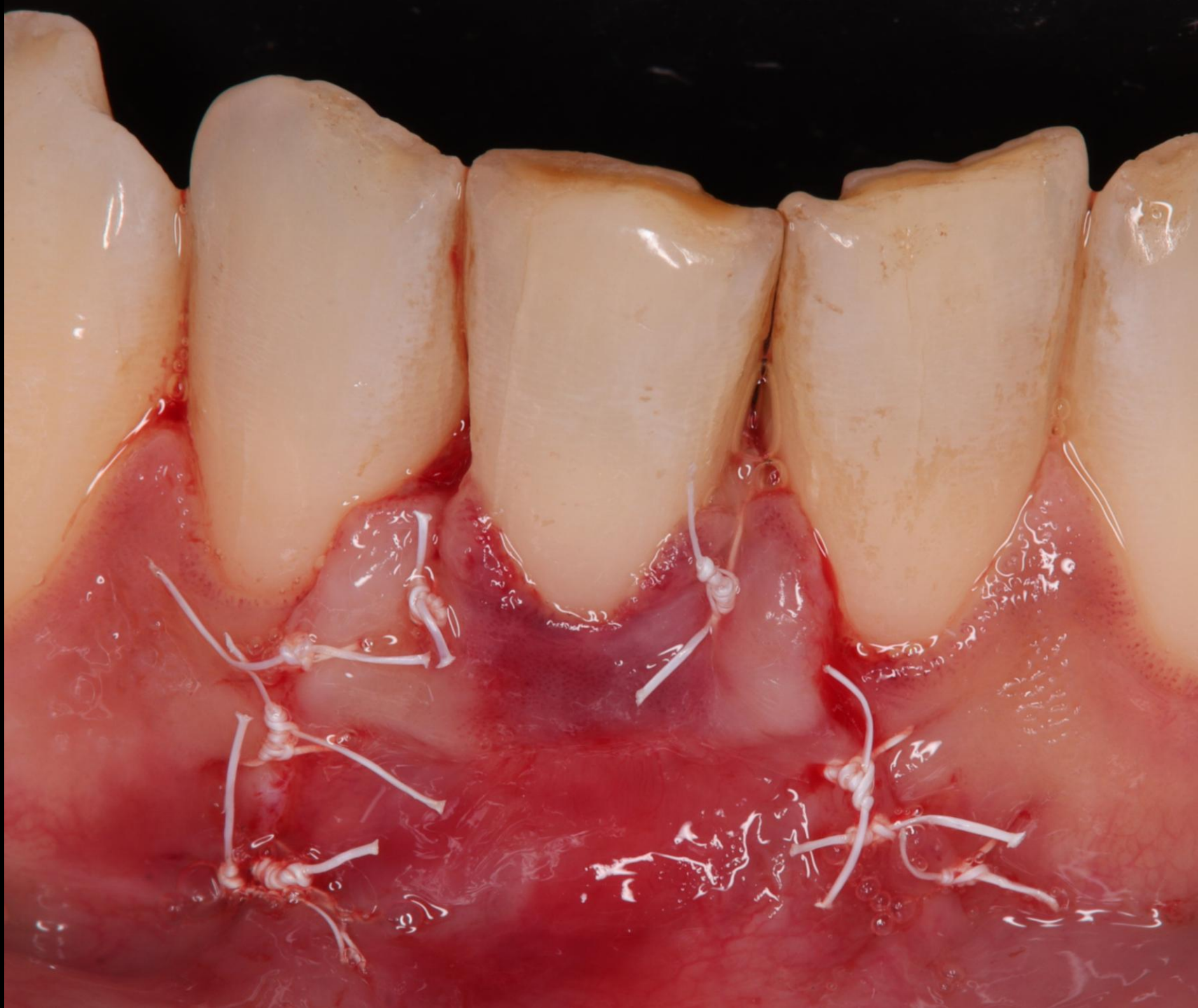

Vindecare la 2 saptamani



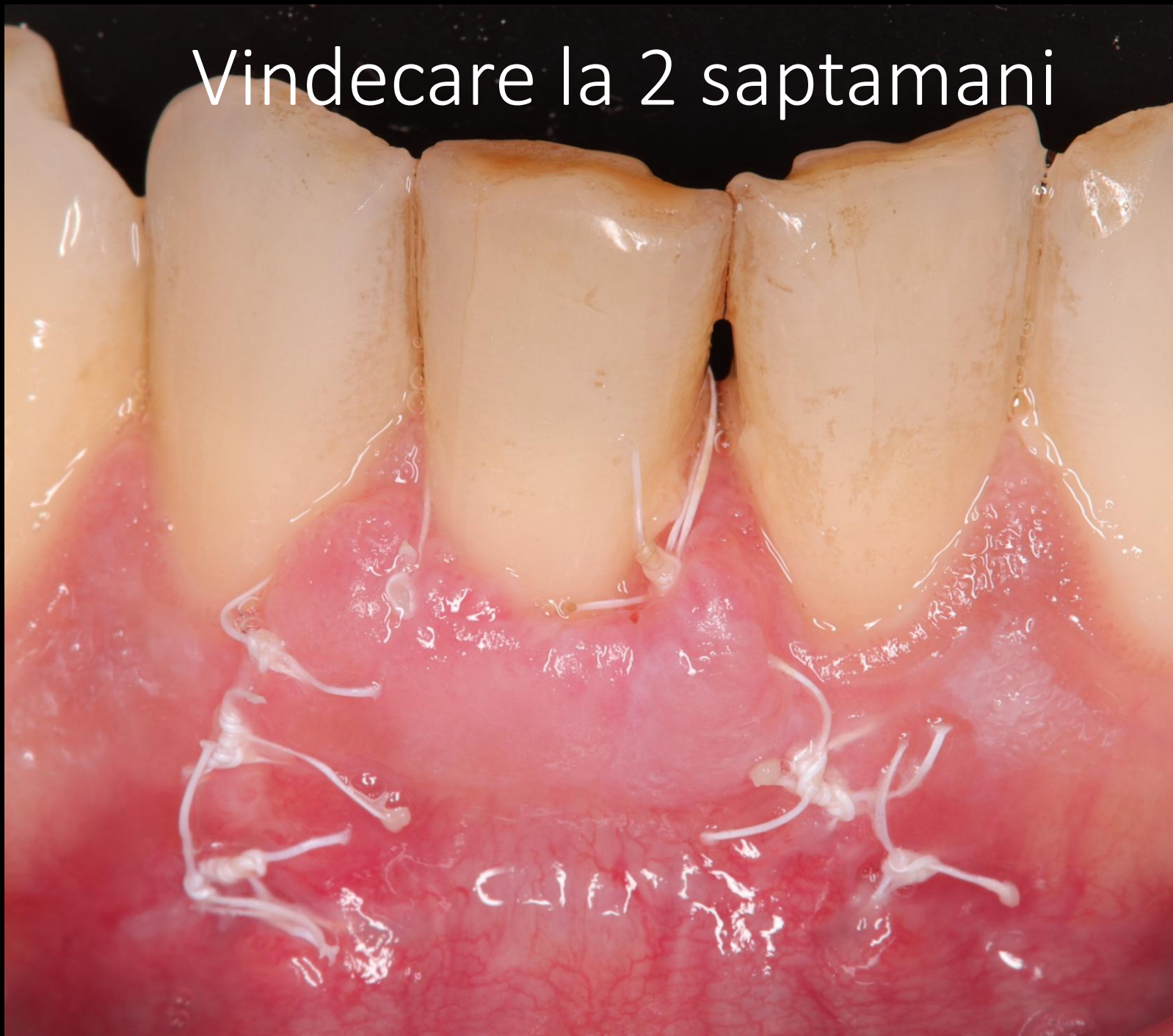

Control la 2 ani



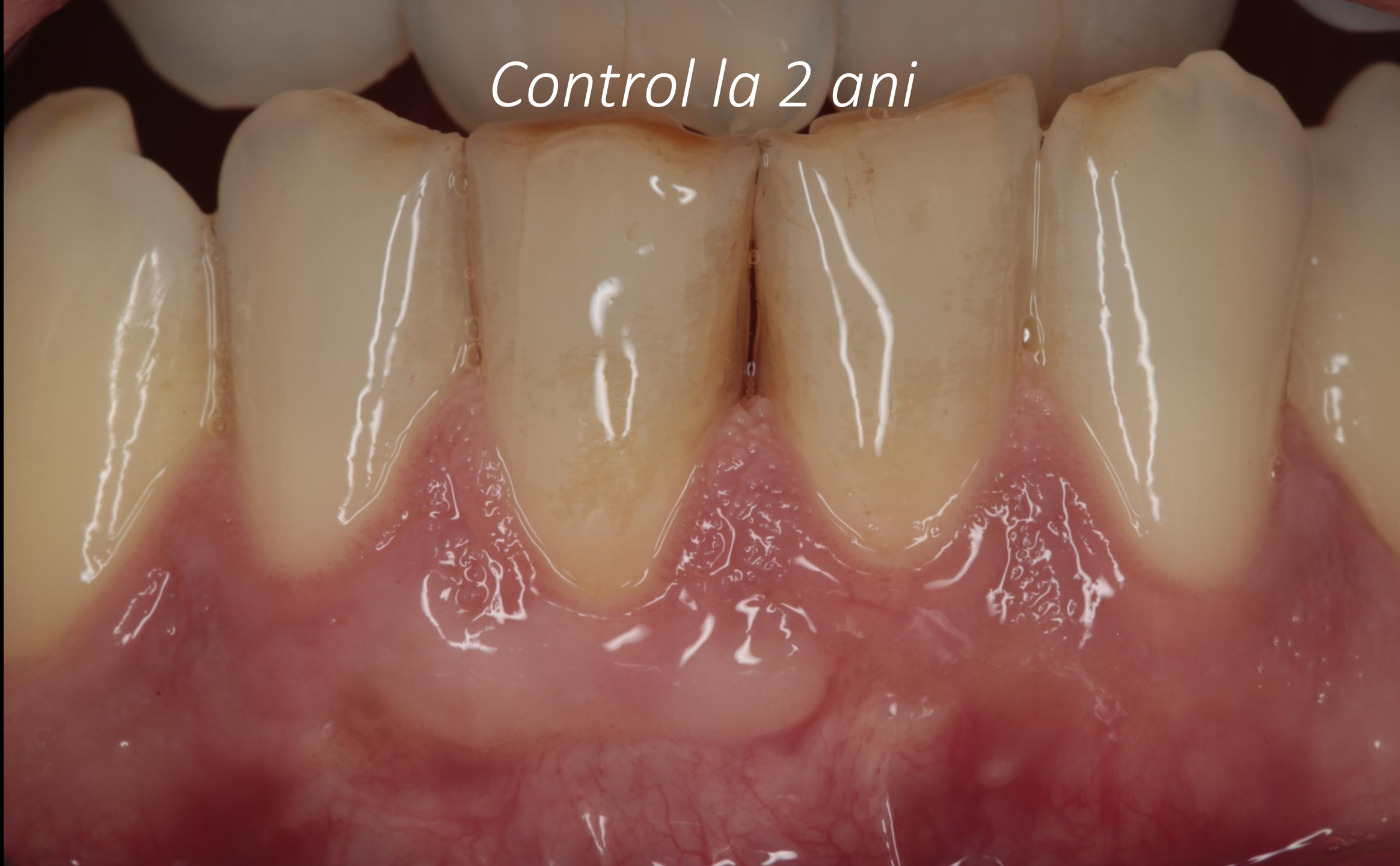

Situatia initiala



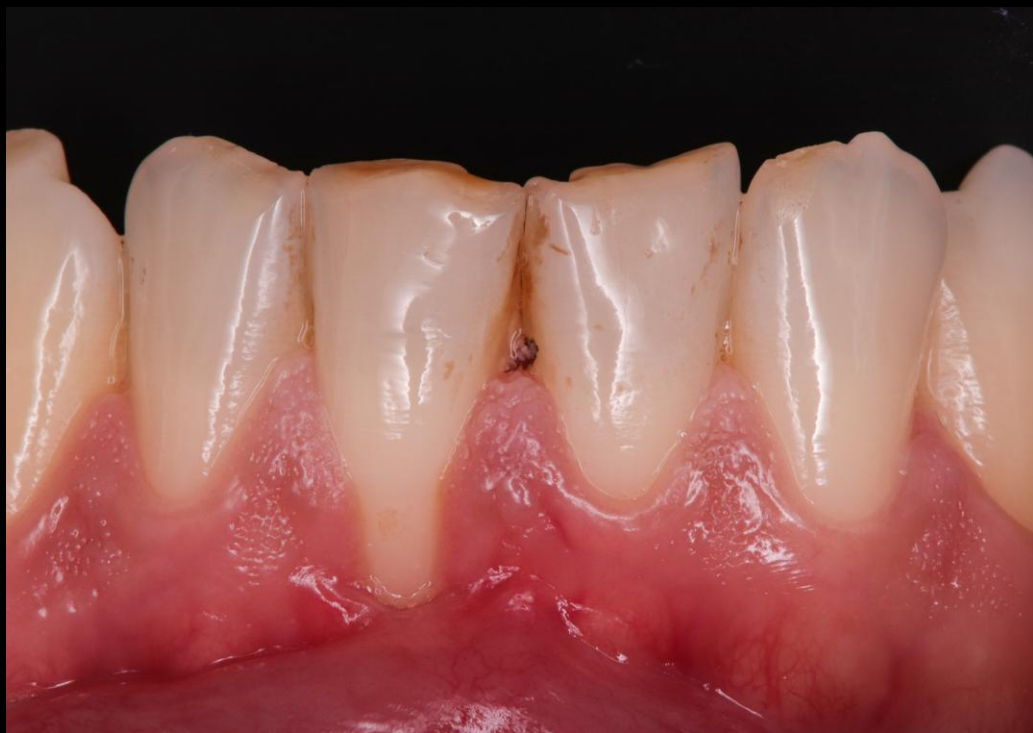

2 ani mai tarziu



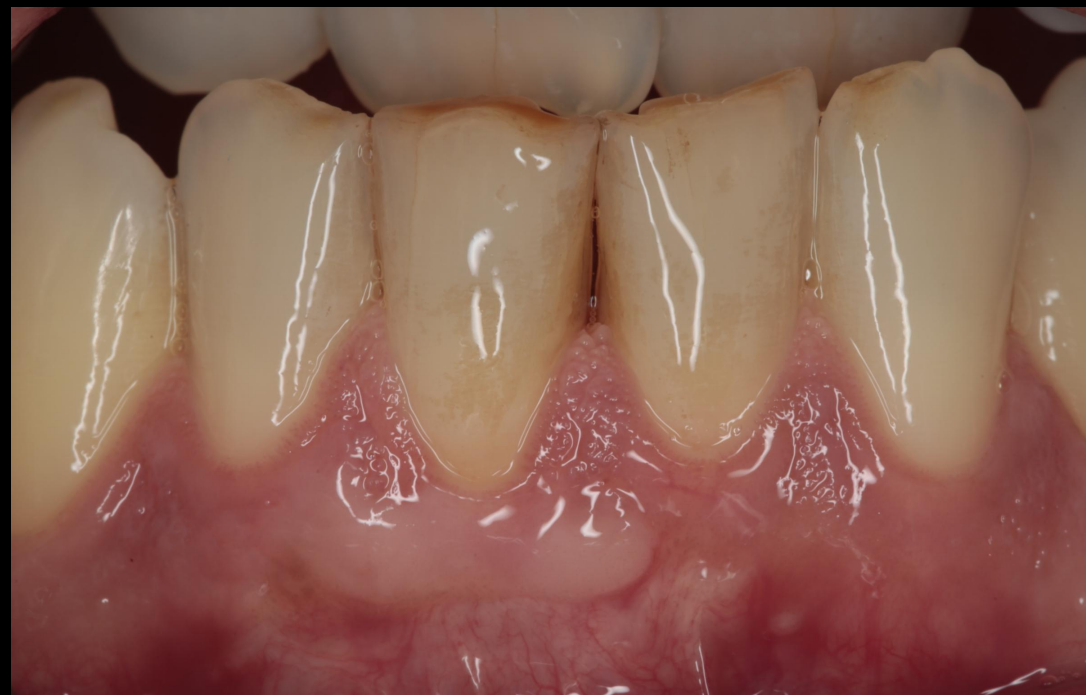

Control la 7 ani

